National Institute for Health and Care Excellence

FINAL

Prostate cancer: diagnosis and management

[F] Evidence review for identifying prostate cancer clinical progression in people with lowto intermediate-risk cancer

NICE guideline NG131

Evidence reviews

May 2019

These evidence reviews were developed by the NICE Guideline Updates Team



Disclaimer

The recommendations in this guideline represent the view of NICE, arrived at after careful consideration of the evidence available. When exercising their judgement, professionals are expected to take this guideline fully into account, alongside the individual needs, preferences and values of their patients or service users. The recommendations in this guideline are not mandatory and the guideline does not override the responsibility of healthcare professionals to make decisions appropriate to the circumstances of the individual patient, in consultation with the patient and/or their carer or guardian.

Local commissioners and/or providers have a responsibility to enable the guideline to be applied when individual health professionals and their patients or service users wish to use it. They should do so in the context of local and national priorities for funding and developing services, and in light of their duties to have due regard to the need to eliminate unlawful discrimination, to advance equality of opportunity and to reduce health inequalities. Nothing in this guideline should be interpreted in a way that would be inconsistent with compliance with those duties.

NICE guidelines cover health and care in England. Decisions on how they apply in other UK countries are made by ministers in the <u>Welsh Government</u>, <u>Scottish Government</u>, and <u>Northern Ireland Executive</u>. All NICE guidance is subject to regular review and may be updated or withdrawn.

Copyright

© NICE 2019 All rights reserved. Subject to Notice of rights.

ISBN: 978-1-4731-3375-4

Contents

RQ3 identifying prostate cancer clinical progression in people with low - intermediate risk cancer	5
Review question	5
Introduction	5
Methods and process	6
Clinical evidence	6
Summary of clinical studies included in the evidence review	8
Quality assessment of clinical studies included in the evidence review	12
Economic evidence	12
Summary of studies included in the economic evidence review	12
Economic model	13
Evidence statements	13
The committee's discussion of the evidence	15
Appendices	18
Appendix A – Review protocols	
Appendix B – Methods	24
Appendix C – Literature search strategies	29
Appendix D – Clinical evidence study selection	31
Appendix E – evidence tables	33
Clinical evidence tables	33
Economic evidence	41
Appendix F – GRADE tables	43
Appendix G – Excluded studies	46
Clinical studies	46
Economic studies	59
Appendix H – References	62
Appendix I– Research recommendations	

RQ3 identifying prostate cancer clinical progression in people with low - intermediate risk cancer

Review question

 Which of the following, alone or in combination, constitutes the most clinically and cost- effective pathway for excluding the clinically significant progression of prostate cancer in people with low to intermediate risk (as defined in NICE CG175): Multiparametric/ functional MRI, TRUS biopsy, Transperineal template biopsy?

Introduction

Following histological diagnosis of prostate cancer, the biochemical, clinical, histological features are combined, often with imaging features, to assess the risk that the cancer poses to the person's health. Many cancers are deemed low or intermediate risk, and the treatment of the cancer with radiotherapy or surgery may be, in the short term at least, more potentially harmful than a surveillance strategy.

This review question set out to determine which tests are the most effective in monitoring those on active surveillance, balancing the need for early detection of disease progression and intervention against the morbidity and anxiety of repeated biopsy.

The diagnostic accuracy of multiparametric MRI (mpMRI) alone, TRUS biopsy alone and mpMRI influenced biopsy were compared, using transperineal template biopsy and radical prostatectomy samples as reference standards.

This review identified studies that fulfilled the conditions specified in Table 1. For full details of the review protocol, see appendix A.

Population	People with low to intermediate risk prostate cancer
Index tests	 Multiparametric MRI MRI influenced TRUS biopsy (MRI-targeted and MRI-guided TRUS biopsy)TRUS biopsy alone (systematic or standard) <i>TRUS biopsy also referred to as saturation or extended biopsy</i>
Reference standard	Transperineal template biopsyTRUS biopsyRadical prostatectomy
Outcomes	 Diagnostic accuracy Sensitivity and specificity Likelihood ratios If available from studies reporting diagnostic accuracy we will also extract information on: Number of Adverse events

Table 1: PICO for identifying prostate cancer clinical progression in people with low-intermediate risk cancer

RQ3 identifying prostate cancer clinical progression in people with low - intermediate risk cancer

 psychological aspects of quality of life to be reported 		 Haemorrhage Sepsis Failure to diagnose Pain Sexual dysfunction Urine retention Hospitalisation Prostatitis Missed higher grade cancers Health-related quality of life psychological aspects of quality of life to be reported
---	--	---

Methods and process

This evidence review was developed using the methods and process described in <u>Developing NICE guidelines: the manual.</u> Methods specific to this review question are described in the review protocol in appendix A, and the methods section in appendix B.

The search strategies used in this review are detailed in appendix C.

Declarations of interest were recorded according to <u>NICE's 2014 conflicts of interest</u> policy.

Clinical evidence

Included studies

This review was conducted as part of a larger update of the <u>NICE Prostate Cancer</u> <u>guideline (CG175)</u>.

A systematic literature search for diagnostic cross-sectional studies and systematic reviews of diagnostic cross-sectional studies with a date limit of no earlier than 2007 yielded 5,716 references. These were screened on title and abstract, with 150 full-text papers ordered as potentially relevant diagnostic cross-sectional studies or systematic reviews of diagnostic cross-sectional studies.

Diagnostic cross-sectional studies were excluded if they did not meet the criteria of enrolling patients diagnosed with low- to intermediate prostate cancer and if they did not include the index tests and the reference standards as specified in the protocol. Studies were further excluded at data extraction if it was not possible to calculate sensitivity and specificity or if the study did not meet any of the other criteria in the protocol.

Five papers were included after full text screening.

A second set of searches was conducted at the end of the guideline development process for all updated review questions using the original search strategies, to capture papers published whilst the guideline was being developed. These searches, which included articles up to August 2018, returned 917 references for this review question. These were screened on title and abstract and no additional relevant references was found.

A sixth paper was included following stakeholder comments.

For the evidence tables, GRADE profiles and full references for included studies, please see appendix E, F and appendix H.

Excluded studies

Details of the studies excluded at full-text review are given in appendix H along with a reason for their exclusion. Full references are listed in Appendix I

Summary of clinical studies included in the evidence review

Table 2: Summary of studies identifying prostate cancer clinical progression in people who have low-intermediate risk

Study (year)	Study Period	N	Time on Active surveillance	Index test	Reference Standard	MRI Scoring	MRI Protocol	+ve MRI	Patients were reclassified if the following
Barzell (2012) USA	Between 2002 and 2009	77	3 months	Repeat TRUS Biopsy	Systematic template prostate mapping biopsy using brachytherapy grid under general anaesthesia.	n/a	n/a	n/a	 UCL definition 1: Gleason ≥4+3 and/or maximum cancer core length (CCLmax) ≥6mm UCL definition 2: Gleason ≥3+4 and/or CCLmax ≥4mm Epstein 1 Epstein 2
Chen (2017) Singapore	Not reported	19	Not reported	MRI targeted biopsy	Robotic transperineal template biopsy	"PIRAD S v1 2014 onwards used the PIRADS v2 "	Included - '3Tesla scanner - multi channel phased channel array coil - T2 weighted images in the axial, coronal and sagittal planes - Diffusion weighted imaging in the axial plane (b values 0-50, 500 and 1000s/mm2) and DCE images	≥3	Gleason component Grade 4 or higher grade

Study (year)	Study Period	N	Time on Active surveillance	Index test	Reference Standard	MRI Scoring	MRI Protocol	+ve MRI	Patients were reclassified if the following
Da Rosa (2015) Canada	March 2011 to December 2012	81	Median (IQR) 38 months (0.9-162)	MRI ultrasound fusion	TRUS Biopsy	Likert Scale	3Tesla MRI imaging system without an endorectal coil. A six channel cardiac surface coil was positioned over the pelvis. Multiparametric MRI combining axial, sagittal and coronal t2- weighted, diffusion weighted , b values 100, 400, 1000 slice thickness 3 mm	≥4	Any cancer of Gleason score ≥7 - Gleason score = 6 with >50% involvement in any one core
Feng (2015) USA	January 2010 to July 2013	342	Not reported	mpMRI	Radical Prostatectomy	PIRADS	Imaging using 3.0T MRI system equipped with a 12-channel pelvic phased array coil. Anatomic images included T1- and T2 weighted turbo spin echo, acquired in the axial, sagittal and coronal planes. Diffusion weighted imaging was acquired using a standard single-shot echo planar imaging sequence. The orthogonal diffusion directions including a single b0	3 – 9uspicio us Extraca psular Extensio n (ECE) 4 and 5- definite ECE	Presence of extracapsular extension disease – Defined as presence of tumour beyond the confines of the prostate

Study (year)	Study Period	N	Time on Active surveillance	Index test	Reference Standard	MRI Scoring	MRI Protocol	+ve MRI	Patients were reclassified if the following
							measurement were acquired at 2 nonzero b values 400 and 800s/mm2		
Pessoa (2017) Brazil	March 2014 to January 2016	105	Max 6 months	MRI targeted biopsy	12 core systematic biopsy	PIRADS v1	mpMRI images were evaluated using axial- oblique, fast spin-echo T2 –weighted, diffusion weighted imaging and dynamic contrast enhanced – MRI or a 16 channel cardiac surface external 3.0T MRI system.	≥2	If the confirmatory biopsy established significant cancer and was determined as any fragment with Gleason ≥7, more than three fragments positive for prostate cancer, or a highest tumour volume in any core >50%

Study (year)	Study Period	N	Time on Active surveillance	Index test	Reference Standard	MRI Scoring	MRI Protocol	+ve MRI	Patients were reclassified if the following
Thurtle (2018) United Kingdom	From 2011 onwards	145	Median 39 months (Range 15- 63 months)	Multiparam etric MRI, prostate specific Antigen	Systematic biopsies (transperineal or transrectal biopsy)	Likert scale	on a 3-T Discovery MR750-HDx or 1.5-T MR450 system (GE Healthcare, Waukesha, WI, USA) with a surface phased-array coil, including standard anatomical and functional diffusion- weighted imaging using multiple b-values,	≥3	Progression on AS was defined as pathological progression on a re- biopsy or progression on mpMRI from T2 to T3. Pathological progression was defined as a Grade Group increase between diagnostic and repeat biopsy.

See appendix E for full evidence tables.

Quality assessment of clinical studies included in the evidence review

See appendix G for full GRADE tables.

Economic evidence

Standard health economics filters were applied to the clinical search strategy for this review question. In total, 802 references were returned, of which 790 could be confidently excluded on screening of titles and abstracts. The remaining 12 studies were reviewed in full text, and all of them were found not to be relevant.

An additional study was identified by the committee and found to be relevant.

Included studies

The role of multiparametric magnetic resonance imaging in active surveillance for men with low-risk prostate cancer: A cost-effectiveness modelling study, by Patel et al. (2018)

Excluded studies

Details of studies excluded after consideration at the full-text stage are provided in appendix H.

Summary of studies included in the economic evidence review

Patel et al. (2018) developed a probabilistic lifetime Markov model with yearly cycles to accumulate the cost, adopting the healthcare perspective and using the € of year 2016, and health outcomes, measured by quality adjusted life years (QALYs), of 3 strategies to follow-up people with low-risk prostate cancer. The strategies were:

- Trans-rectal ultrasound (TRUS) guided biopsy every 3 years;
- Multi-parametric magnetic resonance imaging (Mp-MRI), and if positive, TRUS guided biopsy every 3 years;
- Mp-MRI only every 3 years.

The model consisted of 5 health states:

- Low-risk disease;
- Low-risk post-treatment;
- High-risk disease;
- High-risk post-treatment;
- Death due to prostate cancer or any other cause death.

Low-risk prostate cancer was defined as prostate serum antigen (PSA) \leq 10; Gleason score \leq 6. High-risk disease was defined as having Gleason score \geq 7. The accuracy data of the tests and the health-related utility data were obtained from existing literature. The authors applied decrement in utility caused by TRUS and by adverse events associated with prostate cancer treatments. They found that the strategy, where people with low-risk disease received Mp-MRI, and if positive, followed by TRUS, was associated with greater QALYs and less costs than the other two strategies.

RQ3 identifying prostate cancer clinical progression in people with low - intermediate risk cancer

Economic model

This question was not prioritised for economic modelling.

Evidence statements

The evidence statements in these sections are written with reference to the size of the likelihood ratios in the GRADE tables in appendix G, using the interpretation detailed in the methods section on diagnostic test accuracy (<u>Table 3</u>).

Clinical evidence statements

Evidence on TRUS biopsy

- Results that indicate a person suspected of prostate cancer has an increased probability of clinically significant disease (based on positive likelihood ratios):
 - A positive TRUS biopsy leads to a **slight increase** in the probability that a person diagnosed with low- or intermediate-risk prostate cancer has clinically significant disease (Very low-quality evidence from 1 prospective study comprising 124 participants; 95% confidence intervals range from moderate decrease to large increase).
- Results that indicate a person suspected of prostate cancer has a decreased probability of clinically significant disease (based on negative likelihood ratios):
 - A negative TRUS biopsy does not alter the probability that a person diagnosed with low- or intermediate-risk prostate cancer has clinically significant disease (Moderate-quality evidence from 1 prospective study comprising 124 participants; 95% confidence intervals range from slight decrease to slight increase).

Evidence on MRI-influenced biopsy

- Results that indicate a person suspected of prostate cancer has an increased probability of clinically significant disease (based on positive likelihood ratios):
 - A positive MRI-influenced biopsy has **no diagnostic value** in determining clinically significant cancer in a person diagnosed with low risk prostate cancer within 8 weeks of initial prostate biopsy (High quality evidence from 1 crosssectional study comprising 19 participants)
 - A positive MRI-influenced biopsy leads to a moderate increase in the probability of clinically significant cancer in a person diagnosed with low risk prostate cancer within 6 months of initial prostate biopsy (High quality evidence from 1 cross-sectional study comprising 87 participants, 95% confidence intervals ranged from slight increase to moderate increase)
- Results that indicate a person suspected of prostate cancer has a decreased probability of clinically significant disease (based on negative likelihood ratios):
 - A negative MRI-influenced biopsy has no diagnostic value in determining clinically significant cancer in a person diagnosed with low risk prostate cancer within 8 weeks of initial prostate biopsy (High quality evidence from 1 crosssectional study comprising 19 participants)
 - A negative MRI-influenced biopsy leads to a moderate decrease in the probability of clinically significant cancer in a person diagnosed with low risk prostate cancer within 6 months of initial prostate biopsy (High quality evidence from 1 cross-sectional study comprising 87 participants, 95% confidence intervals ranged from slight decrease to moderate decrease moderate decrease to large decrease)

Evidence on MRI/TRUS fusion biopsy

- Results that indicate a person suspected of prostate cancer has an increased probability of clinically significant disease (based on positive likelihood ratios):
 - A positive MRI/TRUS fusion biopsy leads to a large increase in the probability of clinically significant cancer (defined as any cancer of Gleason score 7 or greater) in a person on active surveillance for 38 months (range 0.9-134.7months) (High quality evidence from 1 cross-sectional study comprising 72 participants, 95% confidence intervals ranged from moderate increase to large increase)
 - A positive MRI/TRUS fusion biopsy leads to a moderate increase in the probability of clinically significant cancer (defined as cancer of Gleason score 6 with greater than 50% involvement in any core) in a person on active surveillance for 38 months (range 0.9-134.7months) (Moderate quality evidence from 1 cross-sectional study comprising 72 participants, 95% confidence intervals ranged from moderate increase to large increase)
- Results that indicate a person suspected of prostate cancer has a decreased probability of clinically significant disease (based on negative likelihood ratios
 - A negative MRI/TRUS fusion biopsy does not alter the probability of clinically significant cancer (defined as any cancer of Gleason score 7 or greater) in a person on active surveillance for 38 months (range 0.9-134.7months) (Moderate quality evidence from 1 cross-sectional study comprising 72 participants, 95% confidence intervals ranged from slight decrease to very large decrease)
 - A negative MRI/TRUS fusion biopsy leads to a moderate decrease in the probability of clinically significant cancer (defined as cancer of Gleason score 6 with greater than 50% involvement in any core) in a person on active surveillance for 38 months (range 0.9-134.7months) (Moderate quality evidence from 1 cross-sectional study comprising 72 participants, 95% confidence intervals ranged from slight decrease to large decrease)

Evidence on multiparametric MRI

- Results that indicate a person suspected of prostate cancer has an increased probability of clinically significant disease (based on positive likelihood ratios):
 - A multiparametric MRI PIRADS score ≥ 4 leads to a moderate increase in the probability of clinically significant cancer in a person diagnosed with low risk prostate cancer within 6 months of initial prostate biopsy (High quality evidence from 1 prospective study comprising 105 participants; 95% confidence intervals range from moderate increase to large increase).
 - A multiparametric MRI PIRADS score ≥ 4 leads to a very large increase in the probability of clinical progression (defined as definite extracapsular extension) in a person diagnosed with low risk prostate cancer (High quality evidence from 1 cross-sectional studies comprising 112 participants, 95% confidence intervals ranged from moderate increase to very large increase)
 - A multiparametric MRI PIRADS score ≥ 3 leads to a large increase in the probability of clinically significant cancer (defined as suspicious/definite extracapsular extension) in a person diagnosed with low risk prostate cancer (High quality evidence from 1 cross-sectional studies comprising 112 participants, 95% confidence intervals ranged from moderate increase to very large increase)

RQ3 identifying prostate cancer clinical progression in people with low - intermediate risk cancer

- Results that indicate a person suspected of prostate cancer has a decreased probability of clinically significant disease (based on negative likelihood ratios
 - A multiparametric MRI PIRADS score < 4 leads to a very large decrease in the probability of clinically significant cancer in a person diagnosed with low risk prostate cancer within 6 months of initial prostate biopsy (High quality evidence from 1 cross-sectional study comprising 105 participants, 95% confidence intervals ranged from large decrease to very large decrease)
 - A multiparametric MRI PIRADS score < 4 does not meaningfully alter the probability of clinical progression (defined as definite extracapsular extension) in a person diagnosed with low risk prostate cancer (Moderate quality evidence from 1 cross-sectional studies comprising 112 participants, 95% confidence intervals ranged from slight decrease to moderate decrease)
 - A multiparametric MRI PIRADS score <3 leads to a moderate decrease in the probability of clinical progression (defined as suspicious/definite extracapsular extension) in a person diagnosed with low risk prostate cancer (Moderate quality evidence from 1 cross-sectional studies comprising 112 participants, 95% confidence intervals ranged from slight decrease to large decrease)
- Results that indicate a person on active surveillance has an increased probability of pathological disease progression (based on positive likelihood ratios):
 - A multiparametric MRI PIRADS score ≥ 3 leads to a moderate increase in the probability of pathological disease progression in a person diagnosed with low risk prostate cancer and are on active surveillance for at least a year (Moderate quality evidence from 1 cross-sectional comprising 104 participants, 95% confidence intervals ranged from slight increase to large increase)
- Results that indicate a person on active surveillance has an increased probability of pathological disease progression (based on positive likelihood ratios):
 - A multiparametric MRI PIRADS score <3 does not meaningfully alter the probability of pathological disease progression in a person diagnosed with low risk prostate cancer and are on active surveillance for at least a year (Moderate quality evidence from 1 cross-sectional comprising 104 participants, 95% confidence intervals ranged from slight decrease to moderate decrease)

The committee's discussion of the evidence

Interpreting the evidence

The outcomes that matter most

The committee agreed that the critical outcome was whether or not the index tests could exclude or identify clinical progression of prostate cancer in people on active surveillance for at least 2 years as expressed by likelihood ratios. The majority of the evidence presented was from studies whose follow up was less than a year and therefore it was highly unlikely that the disease would have progressed within the short follow up period. The committee agreed that in studies with short follow up, any changes in the severity of the cancer were likely to be because it was misclassified at diagnosis rather than because the cancer had progressed.

The quality of the evidence

All 6 included studies were at either low or moderate risk of bias because they met most of the elements of a good diagnostic cross-sectional study as assessed using the QUADAS tool. One of the included studies was from the United Kingdom. The

studies had very small sample sizes ranging from 18 participants (Chen et al. 2017) to 124 participants (Barzel et al. 2012).

The committee agreed that the evidence partially addressed the review question as two of the studies addressed restaging of prostate after a few weeks or months of diagnosis (Barzel et al. 2012; Chen et al. 2017; Pessoa et al. 2017) and not clinical progression as investigated by Da Rosa et al. (2015) and Feng et al. (2015).

All the studies included participants diagnosed with low risk prostate cancer apart from Feng et al. (2017) who only described participants as "on active surveillance". None of the study participants had ever had an MRI prior to initial diagnosis.

None of the studies could be meta-analysed because they were all different in terms of index test investigated, reference standard used and definitions of restaging or reclassification criteria.

Though the study by Thurtle et al (2018) reported that it used multiparametric MRI, upon assessment the committee concluded that the technology was bi-parametric MRI. The study was not downgraded because that is functional MRI included in the protocol.

Overall, when the evidence was assessed using GRADE, the evidence ranged from very low to high quality. In cases where the study was very low quality this was due to moderate risk of bias of the study and imprecise 95% confidence intervals.

Benefits and harms

The committee reflected on the evidence from <u>evidence review D and evidence</u> <u>review E</u> in this update investigating multiparametric MRI in biopsy naïve people who are suspected of prostate cancer and people with at least one negative TRUS biopsy respectively.

In evidence review D the committee made recommendations for clinicians to offer multiparametric MRI as the first-line investigation to people with suspected clinically localised prostate cancer. This was based on 3 studies of which two were from the UK (PROMIS (Ahmed et al. 2017); PRECISION (Kasivisvanathan et al. 2018), and Porpiglia et al. 2017). The committee discussed that as a result of these recommendations, anyone suspected of prostate cancer will be offered multiparametric MRI; however they understood that, there will be a cohort of people who received a diagnosis based on prostate biopsy alone. Some of these people may be on active surveillance.

The committee acknowledged that there is strong evidence (from the PROMIS and PRECISON studies presented in <u>evidence review D</u>), on the efficacy of multiparametric MRI in identifying lesions and this evidence could be extended to be part of the monitoring pathway for those people who are on active surveillance.

Evidence from Pessoa et al. (2017) showed that a positive multiparametric MRI influenced biopsy leads to a moderate increase in the probability of clinically significant cancer in a person diagnosed with low risk cancer within 6 months, resulting in restaging or reclassification of the disease. Evidence from Chen et al. (2017) showed that there is no diagnostic value in carrying out the same investigation in those diagnosed with low risk prostate cancer 8 weeks prior. The participants in both studies had not had a pre-biopsy MRI.

Evidence from Thurtle et al. (2018) showed that a positive multiparametric score of Likert 3 and above leads to a moderate increase in the probability of identifying

pathological progression in people on active surveillance. The study showed that mpMRI was able to identify a change in their prostate cancer at follow up of at least a year.

Based on all the evidence described above, the committee made a "strong" recommendation to offer multiparametric MRI to those people who are enrolled for active surveillance and have not had a pre-biopsy MRI. The committee agreed that multiparametric MRI should be used to either confirm or restage disease in people initially diagnosed with low risk prostate cancer on prostate biopsy alone.

Based on the evidence, the committee recommended clinicians consider multiparametric MRI in those people who have been on active surveillance and have not had a multiparametric MRI before. Evidence from Feng et al. (2015) showed that a positive multiparametric MRI score (defined as PIRADS score \geq 3 and >4) has good diagnostic value leading to a large or very large increase in the probability of identifying clinical progression in people on active surveillance. The evidence from Da Rosa (2015) also contributed to the evidence for this recommendation as the study showed that a positive MRI/TRUS fusion biopsy leads to a large increase in the probability of clinically significant cancer (defined as any cancer of Gleason score 7 or greater) in a person on active surveillance for 38 months. Both study populations had not had a pre biopsy MRI prior to being on active surveillance.

The committee also noted that there is a UK study currently underway that will be able to provide evidence to support this review question. However, the completion date and likely publication date is unknown at the time of this review.

The committee considered the evidence from <u>evidence review E: 'Managing people</u> <u>at risk'</u> to help amend the suggested active surveillance protocol (<u>table x</u>). They suggested that clinicians should monitor PSA kinetics namely PSA density and PSA velocity because the evidence from <u>review E</u> showed these tests had the best balance between identifying and excluding prostate cancer.

Cost effectiveness and resource use

The committee reviewed the included economic evidence. It agreed that the included cost-utility analysis provided partially applicable evidence as it was based on a non-UK study. The committee noted some limitations of the analyses, particularly that the MRI-influenced biopsy every three years was not compared to regimens with different frequencies. In addition, it noted that any biopsy procedures should be triggered by positive findings on screening tests, e.g. PSA density.

The committee agreed that the economic evidence provided by Patel et al. (2018) was not sufficient to influence the recommendations made based on the clinical evidence. It confirmed the positive role of the use of MRI to make prostate biopsy more efficient and this would not have a significant resource impact. Thus, the committee concluded that the clinical evidence is sufficient to underpin its recommendation about considering the MRI-influenced prostate biopsy for people on active surveillance showing positive findings on PSA derivatives tests, e.g. PSA density to identify prostate cancer progression.

Appendices

Appendix A – Review protocols

Review protocol for identifying prostate cancer clinical progression in people with low - intermediate risk cancer

ID	Field (based on PRISMA-P	Content
I	Review question	 Which of the following, alone or in combination, constitutes the most clinical and cost- effective pathway for excluding the clinically significant progression of prostate cancer in people with low to intermediate risk (as defined in NICE CG175) Multiparametric/ functional MRI TRUS biopsy Transperineal template biopsy?
II	Type of review question	Diagnostic
	Objective of the review	To determine which of the following is the most effective accurate pathway for excluding the clinically significant progression of prostate cancer in people with low to intermediate risk who are on active surveillance:- Multiparametric/ functional MRI, TRUS biopsy, Transperineal template biopsy, MRI
		targeted biopsy
IV	Eligibility criteria – population/disease/condition/issue/d omain	 People with low to intermediate risk prostate cancer (as defined in NICE CG175) Low risk - <10ng/ML PSA and ≤6 Gleason score and T1-T2a clinical stage Intermediate risk – 10-20ng/m PSA or 7 Gleason score or T2b Clinical stage

RQ3 identifying prostate cancer clinical progression in people with low - intermediate risk cancer

		Or as defined by the study
V	Eligibility criteria – Index tests	 Biparametric/ Multiparametric MRI MRI guided TRUS biopsy (MRI-targeted and MRI-guided TRUS biopsy) TRUS biopsy alone (<i>TRUS biopsy also referred to as saturation or extended biopsy</i>)
VI	Eligibility criteria –reference (gold) standard	 Transperineal template biopsy TRUS biopsy Radical prostatectomy <i>TRUS biopsy also referred to as saturation or extended biopsy</i>
VII	Outcomes and prioritisation	 Diagnostic accuracy Sensitivity and specificity Likelihood ratios If available from studies reporting diagnostic accuracy we will also extract information on: Adverse events Health-related quality of life
VIII	Eligibility criteria – study design	 Diagnostic cross sectional studies Systematic reviews of diagnostic cross-sectional studies
IX	Other inclusion exclusion criteria	 Non English- language papers Unable to calculate 2x2 tables
Х	Proposed sensitivity/sub-group analysis, or meta-regression	 T stage Gleason score or PSA levels

XI	Selection process – duplicate screening/selection/analysis	10% of the abstracts will be reviewed by two reviewers, with any disagreements resolved by discussion or, if necessary, a third independent reviewer. If meaningful disagreements are found between the different reviewers, a further 10% of the abstracts will be reviewed by two reviewers, with this process continued until agreement is achieved between the two reviewers. From this point, the remaining abstracts will be screened by a single reviewer.
XII	Data management (software)	See appendix B below – section 1.3
XIII	Information sources – databases and dates	See appendix C of relevant chapter
		The committee advised that studies on MRI guided biopsy prior to 2007 would not reflect current practice. They advised a date cut off of 2007.
XIV	Identify if an update	Update.
		This is an update of the 2008 clinical guideline, however the 2008 guideline does not identify a specific clinical question.
		Related recommendations:
		1.3.49 For men with evidence of biochemical relapse following radical treatment and who are considering radical salvage therapy:

		• do not offer routine MRI scanning prior to salvage radiotherapy in men with prostate cancer
		• offer an isotope bone scan if symptoms or PSA trends are suggestive of metastases. [2008]
XV	Author contacts	Guideline updates team, National Institute for Health and Care Excellence (contact adam.okeefe@nice.org.uk)
XVI	Highlight if amendment to previous protocol	For details please see section 4.5 of <u>Developing NICE guidelines: the manual</u>
XVII	Search strategy – for one database	For details please see appendix C of relevant chapter
XVIII	Data collection process – forms/duplicate	A standardised evidence table format will be used, and published as appendix E (clinical evidence tables) or H (economic evidence tables).
XIX	Data items – define all variables to be collected	For details please see evidence tables in appendix E (clinical evidence tables) or H (economic evidence tables).
XX	Methods for assessing bias at outcome/study level	See Appendix B below – see section 1.6.1
XXI	Criteria for quantitative synthesis (where suitable)	See Appendix B below

XXII	Methods for analysis – combining studies and exploring (in)consistency	See Appendix B below – see section 1.6.2
XXIII	Meta-bias assessment – publication bias, selective reporting bias	See Appendix B below – see section 1.6.3 and 1.6.5
XXIV	Assessment of confidence in cumulative evidence	See Appendix B below - see section 1.6.3
XXV	Rationale/context – Current management	For details please see the introduction to the evidence review in the main file.
XXVI	Describe contributions of authors and guarantor	A multidisciplinary committee will develop the guideline update. The committee was convened by the NICE Guideline Updates Team and chaired by Waqaar Shah in line with section 3 of Developing NICE guidelines: the manual <u>.</u>
		Staff from NICE will undertake systematic literature searches, appraise the evidence, conduct meta-analyses and cost-effectiveness analyses where appropriate, and draft the evidence review in collaboration with the committee. For details please see Developing NICE guidelines: the manual.
XXVI I	Sources of funding/support	The NICE Guideline Updates Team is an internal team within NICE.
XXVI II	Name of sponsor	The NICE Guideline Updates Team is an internal team within NICE.

XXIX	Roles of sponsor	The NICE Guideline Updates Team is an internal team within NICE.
xxx	PROSPERO registration number	N/A

Appendix B – Methods

Evidence of effectiveness of interventions

Diagnostic test accuracy evidence

In this guideline, diagnostic test accuracy (DTA) data are classified as any data in which a feature – be it a symptom, a risk factor, a test result or the output of some algorithm that combines many such features – is observed in some people who have the condition of interest at the time of the test and some people who do not. Such data either explicitly provide, or can be manipulated to generate, a 2x2 classification of true positives and false negatives (in people who, according to the reference standard, truly have the condition) and false positives and true negatives (in people who, according to the reference standard, do not).

The 'raw' 2x2 data can be summarised in a variety of ways. Those that were used for decision making in this guideline are as follows:

- **Positive likelihood ratios** describe how many times more likely positive features are in people with the condition compared to people without the condition. Values greater than 1 indicate that a positive result makes the condition more likely.
 - \circ LR⁺ = (TP/[TP+FN])/(FP/[FP+TN])
- **Negative likelihood ratios** describe how many times less likely negative features are in people with the condition compared to people without the condition. Values less than 1 indicate that a negative result makes the condition less likely.
 - \circ LR⁻ = (FN/[TP+FN])/(TN/[FP+TN])
- **Sensitivity** is the probability that the feature will be positive in a person with the condition.
 - o sensitivity = TP/(TP+FN)
- **Specificity** is the probability that the feature will be negative in a person without the condition.
 - o specificity = TN/(FP+TN)

The following schema, adapted from the suggestions of Jaeschke et al. (1994), was used to interpret the likelihood ratio findings from diagnostic test accuracy reviews.

Value of likelihood ratio	Interpretation		
LR ≤ 0.1	Very large decrease in probability of disease		
0.1 < LR ≤ 0.2	Large decrease in probability of disease		
0.2 < LR ≤ 0.5	Moderate decrease in probability of disease		
0.5 < LR ≤ 1.0	Slight decrease in probability of disease		
1.0 < LR < 2.0	Slight increase in probability of disease		
2.0 ≤ LR < 5.0	Moderate increase in probability of disease		
5.0 ≤ LR < 10.0	Large increase in probability of disease		
LR ≥ 10.0	Very large increase in probability of disease		

Table 3: Interpretation of likelihood ratios

The schema above has the effect of setting a minimal important difference for positive likelihoods ratio at 2, and a corresponding minimal important difference for negative likelihood ratios at 0.5. Likelihood ratios (whether positive or negative) falling between these thresholds were judged to indicate no meaningful change in the probability of disease.

Evidence statements

The evidence statements were based on likelihood ratios (a MID for positive likelihoods ratio was set at 2, and a corresponding MID for negative likelihood ratios at 0.5) and these are classified in to one of four categories:

- Situations where the data are only consistent, at a 95% confidence level, with an effect in one direction (i.e. one that is 'statistically significant'), and the magnitude of that effect is most likely to meet or exceed the MID (i.e. the point estimate is not in the zone of equivalence). In such cases, we state that the index test lead to a moderate, large and very large increase/decrease in probability of disease
- Situations where the data are only consistent, at a 95% confidence level, with an effect in one direction (i.e. one that is 'statistically significant'), but the magnitude of that effect is most likely to be less than the MID (i.e. the point estimate is in the zone of equivalence). In such cases, we state that the index test could not meaningfully alter the probability of disease.
- In all other cases, we state that the index test could not alter the probability between the comparators
- When the likelihood ratios were reversed for example positive likelihood ratio of 0.1 and negative likelihood ratio of 3, we state that the index test has no diagnostic value.

Quality assessment

Individual studies were quality assessed using the QUADAS-2 tool, which contains four domains: patient selection, index test, reference standard, and flow and timing. Each individual study was classified into one of the following two groups:

- Low risk of bias Evidence of non-serious bias in zero or one domain.
- Moderate risk of bias Evidence of non-serious bias in two domains only, or serious bias in one domain only.
- High risk of bias Evidence of bias in at least three domains, or of serious bias in at least two domains.

Each individual study was also classified into one of three groups for directness, based on if there were concerns about the population, index features and/or reference standard in the study and how directly these variables could address the specified review question. Studies were rated as follows:

- Direct No important deviations from the protocol in population, index feature and/or reference standard.
- Partially indirect Important deviations from the protocol in one of the population, index feature and/or reference standard.
- Indirect Important deviations from the protocol in at least two of the population, index feature and/or reference standard.

Methods for combining diagnostic test accuracy evidence

Meta-analysis of diagnostic test accuracy data was conducted with reference to the Cochrane Handbook for Systematic Reviews of Diagnostic Test Accuracy (Deeks et al. 2010).

Where applicable, diagnostic syntheses were stratified by:

• Presenting symptomatology (features shared by all participants in the study, but not all people who could be considered for a diagnosis in clinical practice).

• The reference standard used for true diagnosis.

Where five or more studies were available for all included strata, a bivariate model was fitted using the mada package in R v3.4.0, which accounts for the correlations between positive and negative likelihood ratios, and between sensitivities and specificities. Where sufficient data were not available (2-4 studies), separate independent pooling was performed for positive likelihood ratios, negative likelihood ratios, sensitivity and specificity, using Microsoft Excel. This approach is conservative as it is likely to somewhat underestimate test accuracy, due to failing to account for the correlation and trade-off between sensitivity and specificity (see Deeks 2010).

Random-effects models (der Simonian and Laird) were fitted for all syntheses, as recommended in the Cochrane Handbook for Systematic Reviews of Diagnostic Test Accuracy (Deeks et al. 2010).

In any meta-analyses where some (but not all) of the data came from studies at high risk of bias, a sensitivity analysis was conducted, excluding those studies from the analysis. Results from both the full and restricted meta-analyses are reported. Similarly, in any meta-analyses where some (but not all) of the data came from indirect studies, a sensitivity analysis was conducted, excluding those studies from the analysis.

Modified GRADE for diagnostic test accuracy evidence

GRADE has not been developed for use with diagnostic studies; therefore a modified approach was applied using the GRADE framework. GRADE assessments were only undertaken for positive and negative likelihood ratios, as the MIDs used to assess imprecision were based on these outcomes, but results for sensitivity and specificity are also presented alongside those data.

Cross-sectional and cohort studies were initially rated as high-quality evidence if well conducted, and then downgraded according to the standard GRADE criteria (risk of bias, inconsistency, imprecision and indirectness) as detailed in Table 4 below.

GRADE criteria	Reasons for downgrading quality		
Risk of bias	Not serious: If less than 33.3% of the weight in a meta-analysis came from studies at moderate or high risk of bias, the overall outcome was not downgraded.		
	Serious: If greater than 33.3% of the weight in a meta-analysis came from studies at moderate or high risk of bias, the outcome was downgraded one level.		
	Very serious: If greater than 33.3% of the weight in a meta-analysis came from studies at high risk of bias, the outcome was downgraded two levels.		
	Outcomes meeting the criteria for downgrading above were not downgraded if there was evidence the effect size was not meaningfully different between studies at high and low risk of bias.		
Indirectness	Not serious: If less than 33.3% of the weight in a meta-analysis came from partially indirect or indirect studies, the overall outcome was not downgraded. Serious: If greater than 33.3% of the weight in a meta-analysis came from partially indirect or indirect studies, the outcome was downgraded one level. Very serious: If greater than 33.3% of the weight in a meta-analysis came from indirect studies, the outcome was downgraded to be level. Very serious: If greater than 33.3% of the weight in a meta-analysis came from indirect studies, the outcome was downgraded two levels.		
	Outcomes meeting the criteria for downgrading above were not downgraded if there was evidence the effect size was not meaningfully different between direct and indirect studies.		

Table 4: Rationale for downgrading quality of evidence for diagnostic questions

easons for downgrading quality oncerns about inconsistency of effects across studies, occurring when there unexplained variability in the treatment effect demonstrated across studies
eterogeneity), after appropriate pre-specified subgroup analyses have been inducted. This was assessed using the I ² statistic.
A: Inconsistency was marked as not applicable if data on the outcome was ily available from one study.
ot serious: If the I ² was less than 33.3%, the outcome was not downgraded. erious: If the I ² was between 33.3% and 66.7%, the outcome was owngraded one level.
ery serious: If the I ² was greater than 66.7%, the outcome was downgraded o levels.
utcomes meeting the criteria for downgrading above were not downgraded if ere was evidence the effect size was not meaningfully different between udies with the smallest and largest effect sizes.
the 95% confidence interval for a positive likelihood ratio spanned 2, the atcome was downgraded one level, as the data were deemed to be unsistent with a meaningful increase in risk and no meaningful predictive alue. Similarly, negative likelihood ratios that spanned 0.5 led to downgrading r serious imprecision. Any likelihood ratios that spanned both 0.5 and 2 were owngraded twice, as suffering from very serious imprecision. Automes meeting the criteria for downgrading above were not downgraded if e confidence interval was sufficiently narrow that the upper and lower bounds bould correspond to clinically equivalent scenarios.

The quality of evidence for each outcome was upgraded if either of the following conditions were met:

- Data showing an effect size sufficiently large that it cannot be explained by confounding alone.
- Data where all plausible residual confounding is likely to increase our confidence in the effect estimate.

Publication bias

Publication bias was assessed in two ways. First, if evidence of conducted but unpublished studies was identified during the review (e.g. conference abstracts or protocols without accompanying published data), available information on these unpublished studies was reported as part of the review. Secondly, where 10 or more studies were included as part of a single meta-analysis, a funnel plot was produced to graphically assess the potential for publication bias.

Methods for combining inter-rater agreement evidence

The reliability of agreement for diagnostic data between observers was evaluated using the kappa coefficient. The measure calculates the level of agreement in classification. The general rule of thumb to follow is: if there is no agreement among the classification, then kappa ≤ 0 ; if there is complete agreement then kappa=1 (Fleiss 1971). The following schema (see Table 5), adapted from the suggestions of Fleiss, was used to interpret the level of agreement in diagnostic classification. Random-effects models (der Simonian and Laird) were fitted for all syntheses in R v3.4.0.

In any meta-analyses where some (but not all) of the data came from studies at high risk of bias, a sensitivity analysis was conducted, excluding those studies from the analysis. Results from both the full and restricted meta-analyses are reported. Similarly, in any meta-analyses

where some (but not all) of the data came from indirect studies, a sensitivity analysis was conducted, excluding those studies from the analysis.

Value of kappa	
coefficients	Interpretation
κ < 0	No agreement
0 < κ ≤ 0.2	Poor agreement
0.2 < κ ≤ 0.4	Fair agreement
0.4 < κ ≤ 0.7	Good agreement
0.7 < κ <1.0	Excellent agreement
κ = 1.0	Complete agreement

Table 5: Interpretation of kappa coefficient

Modified GRADE for inter-rater agreement evidence

GRADE has not been developed for use with inter-rater agreement; therefore a modified approach was applied using the GRADE framework. Data from all study types was initially rated as high quality, with the quality of the evidence for each outcome then downgraded or not from this initial point.

GRADE criteria	Reasons for downgrading quality		
Risk of bias	Not serious: If less than 33.3% of the weight in a meta-analysis came from studies at moderate or high risk of bias, the overall outcome was not downgraded.		
	Serious: If greater than 33.3% of the weight in a meta-analysis came from studies at moderate or high risk of bias, the outcome was downgraded one level.		
	Very serious: If greater than 33.3% of the weight in a meta-analysis came from studies at high risk of bias, the outcome was downgraded two levels.		
	Outcomes meeting the criteria for downgrading above were not downgraded if there was evidence the effect size was not meaningfully different between studies at high and low risk of bias.		
Inconsistency	Not serious: If less than 33.3% of the weight in a meta-analysis came from partially indirect or indirect studies, the overall outcome was not downgraded. Serious: If greater than 33.3% of the weight in a meta-analysis came from partially indirect or indirect studies, the outcome was downgraded one level. Very serious: If greater than 33.3% of the weight in a meta-analysis came from indirect studies, the outcome was downgraded two levels. Outcomes meeting the criteria for downgrading above were not downgraded if there was evidence the effect size was not meaningfully different between direct and indirect studies.		
Indirectness	Concerns about inconsistency of effects across studies, occurring when there is unexplained variability in the treatment effect demonstrated across studies (heterogeneity), after appropriate pre-specified subgroup analyses have been conducted. This was assessed using the I ² statistic. N/A: Inconsistency was marked as not applicable if data on the outcome was only available from one study. Not serious: If the I ² was less than 33.3%, the outcome was not downgraded. Serious: If the I ² was between 33.3% and 66.7%, the outcome was downgraded one level. Very serious: If the I ² was greater than 66.7%, the outcome was downgraded two levels.		

 Table 6:
 Rationale for downgrading evidence for inter-rater agreement

GRADE criteria	Reasons for downgrading quality
	Outcomes meeting the criteria for downgrading above were not downgraded if there was evidence the effect size was not meaningfully different between studies with the smallest and largest effect sizes.
Imprecision	If the 95% confidence interval for the kappa coefficient spanned two of the categories in Table 5, it was downgraded one level. If the 95% confidence interval for the kappa coefficient spanned three or more of the categories in Table 5, it was downgraded two levels.
	Outcomes meeting the criteria for downgrading above were not downgraded if the confidence interval was sufficiently narrow that the upper and lower bounds would correspond to clinically equivalent scenarios.

Appendix C – Literature search strategies

Search summary

The search strategies are based on the review protocol provided. The MRI/biopsy terms have been taken from the search strategy used in CG175.

Clinical searches

Source searched for this review question:

- Cochrane Database of Systematic Reviews CDSR (Wiley)
- Cochrane Central Register of Controlled Trials CENTRAL (Wiley)
- Database of Abstracts of Reviews of Effects DARE (Wiley)
- Health Technology Assessment Database HTA (Wiley)
- EMBASE (Ovid)
- MEDLINE (Ovid)
- MEDLINE In-Process (Ovid)

The clinical searches were conducted in January 2018.

The MEDLINE search strategy is presented below. It was translated for use in all other databases.

Database: Ovid MEDLINE(R)

- 1 exp Prostatic Neoplasms/
- 2 Prostatic Intraepithelial Neoplasia/

3 (prostat* adj4 (neoplas* or cancer* or carcinoma* or adenocarcinom* or tumour* or tumor* or malignan* or metasta* or angiosarcoma* or sarcoma* or teratoma* or lymphoma* or blastoma* or microcytic* or carcino* or leiomyosarcoma* or lump*)).tw.

- 4 PIN.tw.
- 5 or/1-4
- 6 *Magnetic Resonance Imaging/
- 7 (magnet* adj2 (resonance* or imag* or scan* or spectroscop*)).tw.
- 8 (MR adj2 (resonance* or imag* or scan* or spectroscop*)).tw.
- 9 (Dynamic contrast* enhanc* adj2 (MR* or magnet*)).tw.
- 10 (contrast* adj2 (imag* or scan*)).tw.
- 11 ((MRI or MRSI or MP-MR* or MPMR*) adj4 prostat*).tw.
- 12 turbo spin echo*.tw.

Database: Ovid MEDLINE(R)

- 13 ((diffusion* or weight*) adj2 imag*).tw.
- 14 ((DWI or DCE-MRI or T2W or TSE or T2-weighted MRI*) adj4 prostat*).tw.
- 15 (Multi-parametric or multiparametric* or biparametric* or bi-parametric*).tw.
- 16 *biopsy/ or *image-guided biopsy/

17 ((transrectal* or trans-rectal* or transperineal* or trans-perineal*) adj2 (ultrasound* or biops*)).tw.

- 18 ((saturat* or extend* or templat*) adj2 (ultrasound* or biops*)).tw.
- 19 ((TRUS or TRUSB) adj4 prostat*).tw.
- 20 or/6-19
- 21 5 and 20

Study design filters and limits

A diagnostic filter was appended to the review question above. The MEDLINE filter is presented below. It were translated for use in the MEDLINE In-Process and Embase databases.

An English language limit has been applied.

A date limit from 2007 was applied as the committee members were confident we would unlikely find studies on MRI guided biopsy prior to 2007 that reflect current practice.

Animal studies and certain publication types (letters, historical articles, comments, editorials, news and case reports) have been excluded.

The MEDLINE diagnostic filter

- 1 (sensitiv: or diagnos:).mp. or di.fs.
- 2 Prostate/dg or Prostatic Neoplasms/dg
- 3 or/1-3

Appendix D – Clinical evidence study selection

Clinical evidence -

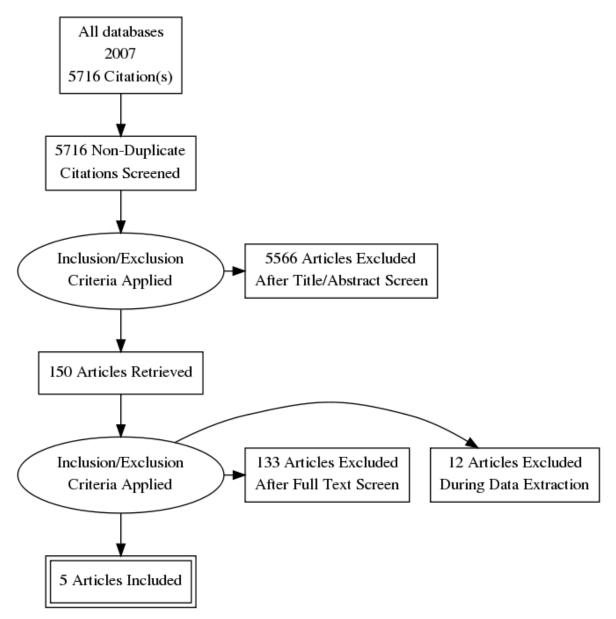

Economic evidence -

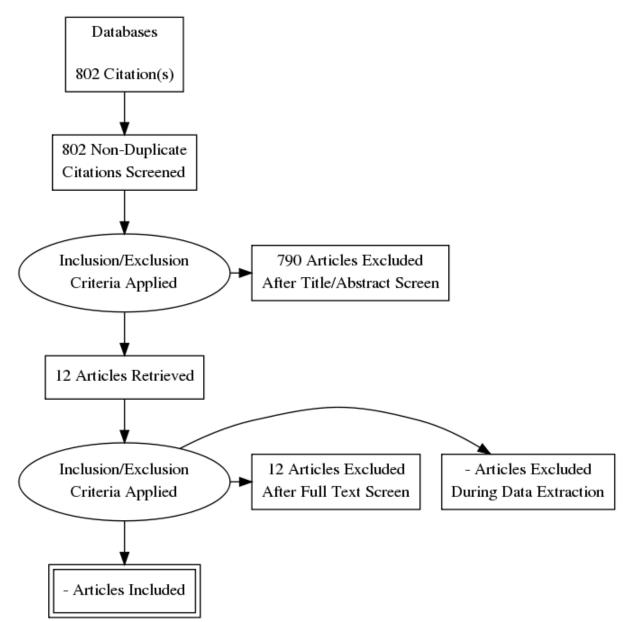

Appendix E – evidence tables

Clinical evidence tables

Identifying prostate cancer clinical progression in people with low - intermediate risk cancer

Short title	Title	Study Characteristics	Quality Assessment
Barzell (2012)	Identifying candidates for active surveillance: An evaluation of the repeat biopsy strategy for men with favourable risk prostate cancer	Study detailsStudy locationUSAStudy settingHospitalStudy datesBetween 2002 and 2009Sources of fundingDepartment of Health's National institute for HealthResearch Biomedical Research Centres fundingscheme, the Medical Research Council (UK).Pelican cancer foundation, Prostate Action and StPeter's TrustInclusion criteriaMen who fulfilled the Epstein low risk definition forprostate cancerExclusion criteriaNone reportedSample characteristicsSample size124 peopleMean age (SD)69.4 years (no SD reported)Mean prostate volume (sd)46.3 ml (no SD)	Patient selection Unclear risk of bias No details were provided on the sampling technique of the study participants. The study was not of a case control design, all patients had both tests done. The authors did not state any exclusion criteria Index test Unclear risk of bias Both tests were carried out at the same time it is unclear whether the researchers were blind to either test results. The thresholds used were all predetermined Reference standard Low risk of bias The reference standard was chosen by the committee and was regarded as gold standard Flow and timing Low risk of bias The TRUS and transperineal biopsy was carried out at the same time. All patients received the same reference standard All patients were included in the analysis Overall risk of bias

Short title	Title	Study Characteristics Mean PSA ng/ml 0.14 ng/ml (no SD) Index test(s) TRUS biopsy repeat biopsy	Quality Assessment Due to uncertainties surrounding patient selection Directness Directly applicable
Chen (2017)	Outcomes of combination MRI-targeted and transperineal template biopsy in restaging low-risk prostate cancer for active surveillance	Reference standard(s) Transperineal prostate biopsy Study type Cross-sectional study Study details Study location Singapore Study setting No details provided Study dates No dates provided Sources of funding None disclosed Inclusion criteria Low risk, low grade, localised prostate cancer Gleason score 6 or less Serum PSA level 10ng/ml or less Clinical stage less than or equal to T2a Sample characteristics Sample size 19 participants- 18 went through to MRI targeted biopsy %female n/a Mean age (SD)	 Patient selection Unclear risk of bias Patient selection details not provided Index test Low risk of bias The surgeon was blinded to the MRI findings" and the reference standard was carried out before the targeted biopsy. The MRI threshold was pre specified using the PIRADS version 1 and 2 depending on the study time period. Reference standard Low risk of bias The reference standard matches protocol and is regarded as the "gold standard" Flow and timing Low risk of bias The authors did not provide the time lapse between the 2 tests. All the patients received the same reference standard and all patients were included in the analysis

Prostate cancer: evidence reviews for diagnosing and managing prostate cancer (May 2019)

Short title	Title	Study Characteristics	Quality Assessment
		65.4 (4.9) years Mean PSA ng/ml 7.3 (1.7) ng/ml Index test(s) Multiparametric MRI high field mpMRI examination obtained with a 3.0T MRI imaging system using a multichannel pelvic phased array coil. High spatial resolution T2- weighted imaging in the axial, sagittal and coronal planes, diffusion weighted imaging in the axial plane (b values 0-50, 500 and 1000s/mm2) and dynamic contrast-enhanced (DCE) images. Targeted biopsy was then planned and performed by cognitive fusion using the same robotic biopsy platform at the same setting as the systematic template biopsy. PIRADS version 1.0 and PIRADS version 2 for studies after December 2014. Reference standard(s) Systematic template biopsy performed under general anaesthetic with the surgeon blinded to the MRI findings, using a robotic transperineal biopsy guidance platform.	Overall risk of bias Low Directness Directly applicable
Da Rosa (2015)	A prospective comparison of MRI-US fused targeted biopsy versus systematic ultrasound-guided biopsy for detecting clinically significant prostate cancer in patients on active surveillance	Study type Cross-sectional study Study details Study location Canada Study setting Single institution Study dates From March 2011 to December 2012 Sources of funding	Patient selection Unclear risk of bias No patient selection details were provided Index test Low risk of bias "The uro-radiologist was blinded to prior biopsy results and previous pathological findings" the threshold was predefined, they used a LIKERT scale.

Prostate cancer: evidence reviews for diagnosing and managing prostate cancer (May 2019)

Short title	Title	Study Characteristics	Quality Assessment
		No financial support declared Inclusion criteria All patient were on active surveillance Referred for biopsy due to rising PSA or appropriate re-biopsy interval according to the AS protocol Exclusion criteria None reported Sample characteristics Sample size 81 participants - 72 included in analysis %female n/a Mean age (SD) 64.8 (range 41-79) years Mean PSA ng/ml 5.0 (range 1.1-17.6) ng/ml Median months on active surveillance 38.0months (range 0.9-134.7) Index test(s) MRI-ultrasound fusion biopsy The MRI protocol was - 3.0T MR imaging system, without an endorectal coil, combining axial, sagittal and coronal T2- weighted, diffusion weighted, b values 100, 400, 1000 and dynamic contrast enhanced imaging. Reference standard(s) TRUS biopsy	Reference standard Low risk of bias The reference was chosen by the committee as the "gold standard" for this review. Flow and timing Low risk of bias the index test and the reference test was carried out by the same operator, however the there was a second operator who was blinded to the location of suspicious lesions on MRI. Overall risk of bias Low Directness Directly applicable
Feng (2015)	Multiparametric magnetic resonance imaging localizes established	Study type Cross-sectional study	Patient selection Unclear risk of bias

Prostate cancer: evidence reviews for diagnosing and managing prostate cancer (May 2019)

Short title	Title	Study Characteristics	Quality Assessment
	extracapsular extension of prostate cancer	Study details Study location USA	Patient selection details not provided. The index test thresholds were predetermined using PIRADS
		Study setting No details provided Study dates Between January 2010 and July 2014 Sources of funding None disclosed	Index test Low risk of bias " All cases were reviewed by a single radiologist with expertise in Prostate MR images"
			Reference standard
		Inclusion criteria None reported	Low risk of bias The reference standard matches protocol and is regarded as the "gold standard".
		Exclusion criteria Patients receiving preoperative androgen deprivation therapy	Flow and timing Unclear risk of bias
		Sample characteristics Sample size 112 participants %female n/a	The authors did not provide the time lapse between the 2 tests. All the patients received the same reference standard and all patients were included in the analysis
		Mean age (SD)	Overall risk of bias
		62.8 (7.5) years Mean PSA ng/ml 8.2 (7.2) ng/ml	Moderate – as a result of the uncertainties surrounding patients selection
		Index test(s) Multiparametric MRI imaging using 3.0T MRI system equipped with a 12- channel pelvic phased array coil. Anatomic images included T1- and T2 weighted turbo spin echo, acquired in the axial, sagittal and coronal planes. Diffusion weighted imaging was acquired using a standard single-shot echo planar imaging sequence. The orthogonal diffusion directions	Directness Directly applicable

Short title	Title	Study Characteristics	Quality Assessment
		including a single b0 measurement were acquired at 2 nonzero b values 400 and 800s/mm2. Reference standard(s) Radical prostatectomy	
Pessoa (2017)	Value of 3-Tesla multiparametric magnetic resonance imaging and targeted biopsy for improved risk stratification in patients considered for active surveillance	Study type Prospective cohort study Study details Study location Brazil Study setting No details provided Study dates Between March 2014 and January 2016 Sources of funding None declared Inclusion criteria Standard Biopsy taken a maximum of 6 months before Low risk, low grade, localised prostate cancer Clinical Stage t1c-t12a cancer Gleason score 6 or less Serum PSA level 10ng/ml or less Life expectancy of >5years Exclusion criteria Previous history of prostate biopsy Prostate surgery Had any contraindication to MRI (e.g. claustrophobia, pacemaker, estimated glomerular filtration rate =50)</td <td> Patient selection Unclear risk of bias Patient selection details not provided, the participants were referrals from other centres, it is unclear if the patient selection strategy could have increased risk of bias. Index test Unclear risk of bias Every man underwent sampling of 12 systematic sites, independent of mpMRI results, MRI images were then considered and appeared on the screen adjacent to the ultrasound, allowing real-time visual estimation comparison of methods and zones of interest. Reference standard Unclear risk of bias The reference standard matches protocol and is regarded as the "gold standard". Flow and timing Unclear risk of bias The authors did not provide the time lapse between the 2 tests. All the patients received the same reference standard and all patients were included in the analysis Overall risk of bias </td>	 Patient selection Unclear risk of bias Patient selection details not provided, the participants were referrals from other centres, it is unclear if the patient selection strategy could have increased risk of bias. Index test Unclear risk of bias Every man underwent sampling of 12 systematic sites, independent of mpMRI results, MRI images were then considered and appeared on the screen adjacent to the ultrasound, allowing real-time visual estimation comparison of methods and zones of interest. Reference standard Unclear risk of bias The reference standard matches protocol and is regarded as the "gold standard". Flow and timing Unclear risk of bias The authors did not provide the time lapse between the 2 tests. All the patients received the same reference standard and all patients were included in the analysis Overall risk of bias

Short title	Title	Study Characteristics	Quality Assessment
		Sample characteristics Sample size 105 participants %female N/A Median Age (IQR) 67 (48-81) years Median PSA level (IQR) ng/ml 7.5 (1.2 - 10.0) Median PSAD (ng/ml/ml) 0.11 (0.04 -0.28) ng/ml/ml Index test(s) Multiparametric MRI Axial-oblique, fast spin-echo T2-weighted, diffusion weighted imaging (DWI), and dynamic contrast- enhanced (DCE) – MRI on a 16 channel cardiac surface, external phased -array coil 3.0t MRI system with standard widespread recommendation for image acquisition. PIRADS version 1 Reference standard(s) Confirmatory Biopsy included a standard biopsy and visual estimation- guided TRUS biopsy	as a result of the uncertainties surrounding patients selection and index test results interpretation Directness Directly applicable
Thurtle (2018)	Progression and treatment rates using an active surveillance protocol incorporating image-guided baseline biopsies and multiparametric magnetic resonance imaging monitoring for men with favourable-risk prostate cancer.	Study type Cross-sectional study Study details Study location United Kingdom Study setting Not disclosed Study dates	Patient selection Unclear risk of bias Not specified - any newly diagnosed patients selecting active surveillance as their preferred management. Index test Low risk of bias All participants had mpMRI and biopst carried out

Short title	Title	Study Characteristics	Quality Assessment
		2011 onwards	Reference standard
		Sources of funding	Low risk of bias
		None declared	
			Flow and timing
		Inclusion criteria	Low risk of bias
		Enrolled in an active surveillance program	All participants had their mpMRI and re-biopsy done
		Men aged 50-80 years with histologically proven prostate cancer	as part of the active surveillamce protocol
		Clinical stage T1-T2, PSA <20ng/ml	Overall risk of bias
		histological Grade Group <2 and <50% overall tumour core involvement	Moderate
		Medically fit for radical treatment options (ECOG 0-	Directness
		1)	Directly applicable
		All were treatment naive and first diagnosis of cancer	
		Only men with a clinical follow up of at least 12 months	
		Exclusion criteria	
		None reported	
		Sample characteristics	
		Sample size	
		145 men	
		Median Age (IQR)	
		64 (IQR 59-68)	
		Median PSA level (IQR) ng/ml	
		6.8 ng/ml (5.2-9.4 ng/ml)	
		Median PSAD (ng/ml/ml)	
		0.13 ng/ml/ml (0.09-0.18)	
		Follow up	
		39 months (range 15-63 months)	

Short title	Title	Study Characteristics	Quality Assessment
		Reference standard(s)	
		Systematic biopsy (transperineal or transrectal)	

Economic evidence

Study,				1	Total			
population, country and quality	Data sources	Other comments	Strategy	Cost (€)	Effect (QALYs)	ICER (€/QALY)	Authors' conclusions	Uncertainty
The Role of	Effectiveness:	A Markov model with a cycle length of 1		Ва	se case		Mp-MRI, if	Probabilistic model
MpMRI in AS for Men with Low-risk	accuracy data for	year; consisting of 5 health states: Low-	1	5,150	18.66	-	positive, followed by	run for 10,000 iterations. Optimal
PCa: A Cost-	TRUS, Mp-MRI and	risk, low-risk-post-treatment, high-risk,	2	4,848	18.67	Dominant	TRUS every 3	strategy remained
effectiveness	MRI-TRUS, obtained	high-risk-post-treatment and death due to PCa or other causes.	3	5,994	18.27	Dominated	years resulted	the same in 90%
Modeling Study Partially applicable very serious limitations ^{a, b, c}	from existing literature (Schoots 2015 and PROMIS) <u>Cost:</u> healthcare perspective, prices in €, 2016 <u>Utility:</u> derived from existing literature, applying decrement associated with biopsy that last for 3 weeks. Also, decrement due to AEs associated with RP or RT	Cost and QALYs discounted by 4 and 1.5% annually 3 strategies for AS were compared: TRUS every 3 years; MRI-TRUS every 3 years; MRI only every 3 years Accuracy data were obtained from studies that addressed different population (people with suspicion of PCa) Transition probability from low-risk to high-risk: was not explicitly clear it was derived.					in greater QALYs and less costs than TRUS only and Mp-MRI only every 3 years to identify high- risk prostate cancer within people with low- risk disease.	of the iterations; the results were robust in one-way sensitivity analysis and scenario analysis.

Study,				٦	Fotal			
population, country and			Strategy	Cost	Effect	ICER	Authors'	
quality	Data sources	Other comments			(QALYs)			Uncertainty
a) Technique	s used in MRI-targeted T	RUS not specified						

a) Techniques used in MRI-targeted TRUS not specified

b) Evidence on accuracy data of tests obtained from studies with different population

c) Uncertainty in the long-run outcome related to progression rate from low- to high-risk

Appendix F – GRADE tables

Identifying prostate cancer clinical progression in people with low - intermediate risk cancer

No. of studies	Study design	Sample size	Sensitivity (95%Cl)	Specificity (95%Cl)	Effect size (95%CI)	Risk of bias	Inconsistency	Indirectness	Imprecision	Quality
TRUS biop	sy- (reference	e standard	transperinea	l template ma	pping biopsy)					
1 study Barzell	Cross- sectional	124	0.10 (0.04, 0.21)	0.93 (0.85, 0.97)	LR- 0.97 (0.87, 1.08)	Serious ¹	N/A	Not serious	Not serious	Moderat
(2012)					LR+ 1.43 (0.44, 4.69)	Serious ¹	N/A	Not serious	Very Serious²	Very Lov
MRI influen	iced biopsy (reference	standard: rob	otic transperi	neal template	biopsy)				
1 study	Cross-	18	0.03(0.01,	0.87 (0.74,	LR- 1.12	Not serious	N/A	Not serious	Not serious	High
Chen	sectional		0.13)	0.94)	(0.98, 1.25)	Not	N/A	Not serious	Serious ³	Moderat
(2017)				LR+0.27	serious					
					(0.06, 1.26)					
Multiparam or less)	etric MRI (re	ference sta	andard: TRUS	biopsy) (peop	. , ,	l Stage t1c-t1	2a cancer, Gleas	on score 6 or les	ss Serum PSA le	evel 10ng/r
or less) 1 study	etric MRI (re Cross- sectional	ference sta	andard: TRUS 0.95 (0.85, 0.98)	biopsy) (peop 0.79(0.65, 0.88)	. , ,	l Stage t1c-t1 Not serious	2a cancer, Gleaso N/A	on score 6 or les Not serious	ss Serum PSA le Not serious	evel 10ng/ı High
	Cross-		0.95 (0.85,	0.79(0.65,	ble with Clinica	Not				-
or less) 1 study Pessoa (2017)	Cross- sectional	105	0.95 (0.85, 0.98)	0.79(0.65, 0.88)	LR- 0.07 (0.02, 0.20) LR+ 4.46 (2.56, 7.75)	Not serious Not serious	N/A	Not serious Not serious	Not serious Not serious	High High
or less) 1 study Pessoa (2017) MRI influen	Cross- sectional	105	0.95 (0.85, 0.98)	0.79(0.65, 0.88)	LR- 0.07 (0.02, 0.20) LR+ 4.46 (2.56, 7.75)	Not serious Not serious	N/A N/A	Not serious Not serious	Not serious Not serious	High High

Reclassification criteria - Any cancer of Gleason score 7 or greater

1 study Da Rosa	Cross- sectional	72	0.83(0.52, 0.96)	0.88 (0.76, 0.94)	LR- 0.19 (0.05, 0.67)	Not serious	N/A	Not serious	Serious ³	Moderate
(2015)					LR+ 7.14 (3.41, 14.98)	Not serious	N/A	Not serious	Not serious	High
Reclassifica	tion criteria - (Gleason so	core of 6 with >	50% involveme	ent in any core					
1 study Da Rosa	Cross- sectional	72	0.76 (0.54, 0.90)	0.80 (0.67, 0.89)	LR- 0.30 (0.14, 0.64)	Not serious	N/A	Not serious	Serious ³	Moderate
(2015)					LR+ 3.89 (2.12, 7.14)	Not serious	N/A	Not serious	Not serious	High
Muliparame	etric MRI (refe	erence sta	ndard: Radica	I prostatector	ny)					
Reclassifica	tion criteria –	suspicious	/definite extrac	apsular extens	ion (mpMRI sc	ore ≥3) (par	ticipants with	clinical prostate stag	e T1c – T2a)	
1 Study Feng	Cross- sectional	112	0.72(0.54, 0.86)	0.90 (0.82, 0.95)	LR- 0.31 (0.17, 0.55)	Not serious	N/A	Not serious	Serious ³	Moderate
(2015)					LR+ 7.51 (3.75, 15.07)	Not serious	N/A	Not serious	Not serious	High
Reclassifica	tion criteria –	definite ex	tracapsular exte	ension (mpMR	I PIRADS scor	e ≥4 (partici	pants with clin	ical prostate stage T	1c – T2a)	
1 study Feng	Cross- sectional	112	0.41 (0.25, 0.60)	0.99(0.92, 1.00)	LR – 0.59 (0.44, 0.81)	Not serious	N/A	Not serious	Serious ³	Moderate
(2015)					LR+ 34.35 (4.67, 252.69)	Not serious	N/A	Not serious	Not serious	High
Muliparame	tric MRI – patl	nological p	rogression (refe	erence standar	d: Systematic	biopsies (tra	ansperineal or	transrectal))		
1 study Thurtle	Cross- sectional	104	0.50 (0.29, 0.71)	0.87 (0.78, 0.93)	LR- 0.58 (0.37, 0.90)	Not serious	N/A	Not serious	Serious ³	Moderate
(2018)					LR+ 3.82 (1.89, 7.72)	Not serious	N/A	Not serious	Serious ³	Moderate

Moderate risk of bias – due to selection bias – unclear how the study participants were selected, downgraded once
 95% confidence interval for likelihood ratio crosses both ends of a defined MID interval – (0.5, 2), downgraded twice

3. 95% confidence interval for likelihood ratio crosses one end of a defined MID interval - (0.5, 2), downgraded once

Appendix G – Excluded studies

Clin	ical studies		
	Short Title	Title	Reason for Exclusion
	Abd-Alazeez (2014)	Can multiparametric magnetic resonance imaging predict upgrading of transrectal ultrasound biopsy results at more definitive histology?	Not possible to calculate a 2x2 table from data presented in the study
	Abdi (2015)	Multiparametric magnetic resonance imaging enhances detection of significant tumor in patients on active surveillance for prostate cancer	Not possible to calculate a 2x2 table from data presented in the study
	Ahallal (2016)	Clinical performance of transperineal template guided mapping biopsy for therapeutic decision making in low risk prostate cancer	Study does not contain any relevant index tests
	Alberts (2017)	Risk-stratification based on magnetic resonance imaging and prostate-specific antigen density may reduce unnecessary follow-up biopsy procedures in men on active surveillance for low-risk prostate cancer	MRI protocol does not satisfy the following criteria - diffusion weighted, contrast enhanced, at least 1.5T and b value of at least 800s/mm2
	Anderson (2015)	Age is associated with upgrading at confirmatory biopsy among men with prostate cancer treated with active surveillance	Study does not contain any relevant index tests
	Arani (2011)	The feasibility of endorectal MR elastography for prostate cancer localization	No reference standard
	Bains (2014)	Diffusion-weighted magnetic resonance imaging detects significant prostate cancer with high probability	Mixed cancer populations
	Bianchi (2016)	Multiparametric magnetic resonance imaging and frozen-section analysis efficiently predict upgrading, upstaging, and extraprostatic extension in patients undergoing nerve-sparing robotic-assisted radical prostatectomy	MRI protocol does not satisfy the following criteria - diffusion weighted, contrast enhanced, at least 1.5T and b value of at least 800s/mm2
	Billing (2015)	Preoperative mp-MRI of the prostate provides little information about staging of prostate carcinoma in daily clinical practice	MRI protocol does not satisfy the following criteria - diffusion weighted, contrast enhanced, at least 1.5T and b value of at least 800s/mm2
	Bloch (2007)	Prostate cancer: Accurate determination of extracapsular extension with high-spatial- resolution dynamic contrast-enhanced and T2-weighted MR imaging - Initial results	MRI protocol does not satisfy the following criteria - diffusion weighted, contrast enhanced, at least 1.5T and b value of at

Short Title	Title	Reason for Exclusion
		least 800s/mm2 Does not give details of the b values
Borkowetz (2015)	Assessment of tumour aggressiveness in tranperineal mri/ultrasound-fusion biopsy in comparison to transrectal systematic prostate biopsy	Conference abstract
Borkowetz (2016)	Direct comparison of multiparametric magnetic resonance imaging (MRI) results with final histopathology in patients with proven prostate cancer in MRI/ultrasonography-fusion biopsy	MRI protocol does not satisfy the following criteria - diffusion weighted, contrast enhanced, at least 1.5T and b value of at least 800s/mm2
Bosco (2016)	Confirmatory biopsy for the assessment of prostate cancer in men considering active surveillance: Reference centre experience	Not possible to calculate a 2x2 table from data presented in the study
Brock (2015)	Fusion of Magnetic Resonance Imaging and Real-Time Elastography to Visualize Prostate Cancer: A Prospective Analysis using Whole Mount Sections after Radical Prostatectomy	MRI protocol does not satisfy the following criteria - diffusion weighted, contrast enhanced, at least 1.5T and b value of at least 800s/mm2
Cerantola (2013)	Can 3T multiparametric magnetic resonance imaging accurately detect prostate cancer extracapsular extension?	Study population unclear
Chabanova (2011)	Prostate cancer: 1.5 T endo-coil dynamic contrast-enhanced MRI and MR spectroscopy - Correlation with prostate biopsy and prostatectomy histopathological data	MRI protocol does not satisfy the following criteria - diffusion weighted, contrast enhanced, at least 1.5T and b value of at least 800s/mm2 Does not give details of the b values
Chamie (2014)	The role of magnetic resonance imaging in delineating clinically significant prostate cancer	Does not contain a population with low risk or intermediate cancer
De Rooij (2014)	Accuracy of multiparametric MRI for prostate cancer detection: A meta-analysis	Systematic review- no additional articles identified for inclusion in this review
de Rooij (2016)	Accuracy of Magnetic Resonance Imaging for Local Staging of Prostate Cancer: A Diagnostic Meta-analysis	Duplicate reference
Dekalo (2017)	High cancer detection rate using cognitive fusion - targeted transperineal prostate biopsies	Does not contain a population with low risk or intermediate

47

Short Title	Title	Reason for Exclusion
Short Hue	Title	cancer
Delongchamps (2011)	Multiparametric MRI is helpful to predict tumor focality, stage, and size in patients diagnosed with unilateral low-risk prostate cancer	Restrospective study looking at participants before their follow up MRI or Biopsy
Delongchamps (2015)	Detection of significant prostate cancer with magnetic resonance targeted biopsies - Should transrectal ultrasound-magnetic resonance imaging fusion guided biopsies alone be a standard of care?	MRI protocol does not satisfy the following criteria - diffusion weighted, contrast enhanced, at least 1.5T and b value of at least 800s/mm2
Dianat (2014)	Performance of multiparametric magnetic resonance imaging in the evaluation and management of clinically low-risk prostate cancer	Systematic review- no additional articles identified for inclusion in this review
Donati (2014)	Prostate MRI: Evaluating tumor volume and apparent diffusion coefficient as surrogate biomarkers for predicting tumor Gleason score	Study population unclear
Eisenberg (2011)	The importance of tumor palpability and transrectal ultrasonographic appearance in the contemporary clinical staging of prostate cancer	No reference standard
Flavell (2014)	Abnormal findings on multiparametric prostate magnetic resonance imaging predict subsequent biopsy upgrade in patients with low risk prostate cancer managed with active surveillance	MRI protocol does not satisfy the following criteria - diffusion weighted, contrast enhanced, at least 1.5T and b value of at least 800s/mm2 B value = 0+600s/mm2
Frye (2017)	Magnetic Resonance Imaging-Transrectal Ultrasound Guided Fusion Biopsy to Detect Progression in Patients with Existing Lesions on Active Surveillance for Low and Intermediate Risk Prostate Cancer	MRI protocol does not satisfy the following criteria - diffusion weighted, contrast enhanced, at least 1.5T and b value of at least 800s/mm2
Gallina (2012)	Unilateral positive biopsies in low risk prostate cancer patients diagnosed with extended transrectal ultrasound-guided biopsy schemes do not predict unilateral prostate cancer at radical prostatectomy	Restrospective study looking at participants before their follow up MRI or Biopsy
Girouin (2007)	Prostate dynamic contrast-enhanced MRI with simple visual diagnostic criteria: Is it reasonable?	MRI protocol does not satisfy the following criteria - diffusion weighted, contrast enhanced, at least 1.5T and b value of at least 800s/mm2

Short Title	Title	Reason for Exclusion
Goeb (2007)	MRI spectroscopy in screening of prostate cancer	Not a relevant study design (crosssectional study)
Gondo (2014)	Multiparametric 3T MRI for the prediction of pathological downgrading after radical prostatectomy in patients with biopsy- proven Gleason score 3 + 4 prostate cancer	Study populaton have high risk prostate cancer
Gordon (2017)	Cost-effectiveness analysis of multiparametric MRI with increased active surveillance for low-risk prostate cancer in Australia	Health economics paper
Guo (2015)	Magnetic resonance imaging on disease reclassification among active surveillance candidates with low-risk prostate cancer: A diagnostic meta-analysis	Systematic review- no additional articles identified for inclusion in this review
Gupta (2016)	Multiparametric prostate MRI: focus on T2- weighted imaging and role in staging of prostate cancer	Review article but not a systematic review
Haider (2016)	Multiparametric Magnetic Resonance Imaging in the Diagnosis of Prostate Cancer: A Systematic Review	Does not contain a population with low risk or intermediate cancer
Hamoen (2018)	Value of Serial Multiparametric Magnetic Resonance Imaging and Magnetic Resonance Imaging-guided Biopsies in Men with Low-risk Prostate Cancer on Active Surveillance After 1 Yr Follow-up	Reference standard in study does not match that specified in protocol
Heijmink (2007)	Prostate cancer: Body array versus endorectal coil MR imaging at 3T - Comparison of image quality, localization, and staging performance	MRI protocol does not satisfy the following criteria - diffusion weighted, contrast enhanced, at least 1.5T and b value of at least 800s/mm2
Hoeks (2014)	Value of 3-T multiparametric magnetic resonance imaging and magnetic resonance-guided biopsy for early risk restratification in active surveillance of low- risk prostate cancer: A prospective multicenter cohort study	Reference standard in study does not match that specified in protocol
Hwii (2011)	The predictability of T3disease in staging MRI following prostate biopsy decreases in patients with high initial PSA and Gleason score	MRI protocol does not satisfy the following criteria - diffusion weighted, contrast enhanced, at least 1.5T and b value of at least 800s/mm2
Itatani (2014)	Triage of low-risk prostate cancer patients with PSA levels 10 ng/mL or less: Comparison of apparent diffusion coefficient	Does not contain a population with low risk or intermediate

Short Title	Title	Reason for Exclusion
	value and transrectal ultrasound-guided target biopsy	cancer
Jin (2015)	Pathological upgrading in prostate cancer patients eligible for active surveillance: Does prostate-specific antigen density matter?	Study does not contain any relevant index tests
Jung (2012)	Local staging of prostate cancer: Comparative accuracy of T2-weighted endorectal MR imaging and transrectal ultrasound	MRI protocol does not satisfy the following criteria - diffusion weighted, contrast enhanced, at least 1.5T and b value of at least 800s/mm2
Kan (2014)	Pre-operative tumor localization and evaluation of extra-capsular extension of prostate cancer: how misleading can it be?	Restrospective study looking at participants before their follow up MRI or Biopsy
Kang (2016)	Predictors of pathological upgrading in low- risk prostate cancer patients without hypointense lesions on an apparent diffusion coefficient map of multiparametric magnetic resonance imaging	No reference standard
Kasivisvanathan (2013)	Transperineal magnetic resonance image targeted prostate biopsy versus transperineal template prostate biopsy in the detection of clinically significant prostate cancer	Included a mixed population of suspected prostate cancer and proven prostate cancer with no sub group analysis
Katz (2014)	Comparison of transperineal mapping biopsy results with whole-mount radical prostatectomy pathology in patients with localized prostate cancer	Study does not contain any relevant index tests
Kim (2014)	Low-risk prostate cancer: The accuracy of multiparametric MR imaging for detection	Not possible to calculate a 2x2 table from data presented in the study The MPMRI modalities were reported separately, unable to combine to see full effect of the MPMRI
Kryvenko (2012)	Findings in 12-core transrectal ultrasound- guided prostate needle biopsy that predict more advanced cancer at prostatectomy: analysis of 388 biopsy-prostatectomy pairs	Does not contain a population with low risk or intermediate cancer
Kuhl (2017)	Abbreviated biparametric prostate MR imaging in men with elevated prostate- specific antigen	MRI protocol does not satisfy the following criteria - diffusion weighted, contrast enhanced, at least 1.5T and b value of at least 800s/mm2

Short Title	Title	Reason for Exclusion
Kulkarni (2007)	Clinical predictors of gleason score upgrading: Implications for patients considering watchful waiting, active surveillance, or brachytherapy	Study does not contain any relevant index tests
Lai (2017)	Factors predicting prostate cancer upgrading on magnetic resonance imaging- targeted biopsy in an active surveillance population	MRI protocol does not satisfy the following criteria - diffusion weighted, contrast enhanced, at least 1.5T and b value of at least 800s/mm2 B value not specified
Leapman (2017)	Association between a 17-gene genomic prostate score and multi-parametric prostate MRI in men with low and intermediate risk prostate cancer (PCa)	No reference standard
Lee (2010)	Is endorectal coil necessary for the staging of clinically localized prostate cancer? Comparison of non-endorectal versus endorectal MR imaging	MRI protocol does not satisfy the following criteria - diffusion weighted, contrast enhanced, at least 1.5T and b value of at least 800s/mm2
Li (2013)	Diagnostic Performance of Contrast Enhanced Ultrasound in Patients with Prostate Cancer. A Meta-Analysis	Study does not contain any relevant index tests
Loggitsi (2017)	Multiparametric Magnetic Resonance Imaging of the Prostate for Tumour Detection and Local Staging: Imaging in 1.5T and Histopathologic Correlation	Follow up of less than 4 weeks
Ma (2017)	The Role of Multiparametric Magnetic Resonance Imaging/Ultrasound Fusion Biopsy in Active Surveillance	Reference standard in study does not match that specified in protocol
Margel (2012)	Impact of multiparametric endorectal coil prostate magnetic resonance imaging on disease reclassification among active surveillance candidates: A prospective cohort study	MRI protocol does not satisfy the following criteria - diffusion weighted, contrast enhanced, at least 1.5T and b value of at least 800s/mm2 Does not give details of the b values
Marliere (2014)	The role of MRI-targeted and confirmatory biopsies for cancer upstaging at selection in patients considered for active surveillance for clinically low-risk prostate cancer	MRI protocol does not satisfy the following criteria - diffusion weighted, contrast enhanced, at least 1.5T and b value of at least 800s/mm2
McCammack (2016)	Restriction spectrum imaging improves MRI-based prostate cancer detection	Reference standard in study does not match that specified in

Short Title	Title	Reason for Exclusion
Short Hue	Title	protocol
Meng (2016)	Relationship between Prebiopsy Multiparametric Magnetic Resonance Imaging (MRI), Biopsy Indication, and MRI- ultrasound Fusion-targeted Prostate Biopsy Outcomes	Included a mixed population of suspected prostate cancer and proven prostate cancer with no sub group analysis
Min (2012)	Usefulness of a combined approach of T1- weighted, T2-weighted, dynamic contrast- enhanced, and diffusion-weighted imaging in prostate cancer	MRI protocol does not satisfy the following criteria - diffusion weighted, contrast enhanced, at least 1.5T and b value of at least 800s/mm2 Study comparing MRI protocols
Monni (2017)	Magnetic resonance imaging in prostate cancer detection and management: A systematic review	Review article but not a systematic review
Moon (2010)	Predictive factors of Gleason score upgrading in localized and locally advanced prostate cancer diagnosed by prostate biopsy	Study does not contain any relevant index tests
Mullins (2013)	Multiparametric magnetic resonance imaging findings in men with low-risk prostate cancer followed using active surveillance	Reference standard in study does not match that specified in protocol
Muthigi (2017)	Missing the Mark: prostate Cancer Upgrading by Systematic Biopsy over Magnetic Resonance Imaging/Transrectal Ultrasound Fusion Biopsy	Not possible to calculate a 2x2 table from data presented in the study
Nahar (2017)	Reclassification Rates of Patients Eligible for Active Surveillance After the Addition of Magnetic Resonance Imaging-Ultrasound Fusion Biopsy: An Analysis of 7 Widely Used Eligibility Criteria	Does not contain a population with low risk or intermediate cancer
Nelson (2013)	Repeat prostate biopsy strategies after initial negative biopsy: meta-regression comparing cancer detection of transperineal, transrectal saturation and MRI guided biopsy (Provisional abstract)	Does not contain a population with low risk or intermediate cancer
Nogueira (2010)	Focal Treatment or Observation of Prostate Cancer: Pretreatment Accuracy of Transrectal Ultrasound Biopsy and T2- weighted MRI	MRI protocol does not satisfy the following criteria - diffusion weighted, contrast enhanced, at least 1.5T and b value of at least 800s/mm2
Novis (2011)	Clinically low-risk prostate cancer: evaluation with transrectal doppler ultrasound and functional magnetic resonance imaging	MRI protocol does not satisfy the following criteria - diffusion weighted, contrast enhanced,

Short Title	Title	Reason for Exclusion
		at least 1.5T and b value of at least 800s/mm2
Numao (2007)	Improved Accuracy in Predicting the Presence of Gleason Pattern 4/5 Prostate Cancer by Three-Dimensional 26-Core Systematic Biopsy	Reference standard in study does not match that specified in protocol
Ouzzane (2015)	Magnetic Resonance Imaging Targeted Biopsy Improves Selection of Patients Considered for Active Surveillance for Clinically Low Risk Prostate Cancer Based on Systematic Biopsies	Does not contain a population with low risk or intermediate cancer
Park (2007)	Comparison of phased-array 3.0-T and endorectal 1.5-T magnetic resonance imaging in the evaluation of local staging accuracy for prostate cancer	MRI protocol does not satisfy the following criteria - diffusion weighted, contrast enhanced, at least 1.5T and b value of at least 800s/mm2 Does not give details of the b values and contrast enhancement
Park (2010)	The role of endorectal magnetic resonance imaging in predicting extraprostatic extension and seminal vesicle invasion in clinically localized prostate cancer	MRI protocol does not satisfy the following criteria - diffusion weighted, contrast enhanced, at least 1.5T and b value of at least 800s/mm2
Park (2014)	Prostate cancer: Role of pretreatment multiparametric 3-T MRI in predicting biochemical recurrence after radical prostatectomy	Study populaton have high risk prostate cancer
Park (2014)	Influence of magnetic resonance imaging in the decision to preserve or resect neurovascular bundles at robotic assisted laparoscopic radical prostatectomy	MRI protocol does not satisfy the following criteria - diffusion weighted, contrast enhanced, at least 1.5T and b value of at least 800s/mm2 Does not give details of the b values
Park (2014)	Role of multiparametric 3.0-Tesla magnetic resonance imaging in patients with prostate cancer eligible for active surveillance	Restrospective study looking at participants before their follow up MRI or Biopsy
Park (2016)	Prediction of biochemical recurrence after radical prostatectomy with PI-RADS version 2 in prostate cancers: initial results	Study does not contain any relevant index tests
Peltier (2016)	Results of a comparative analysis of magnetic resonance imaging-targeted versus three-dimensional transrectal	Does not contain a population with low risk or intermediate

Short Title	Title	Person for Evolution
Short Title		Reason for Exclusion
	ultrasound prostate biopsies: Size does matter	cancer
Рере (2016)	Detection rate for significant cancer at confirmatory biopsy in men enrolled in Active Surveillance protocol: 20 cores vs 30 cores vs MRI/TRUS fusion prostate biopsy	MRI protocol does not satisfy the following criteria - diffusion weighted, contrast enhanced, at least 1.5T and b value of at least 800s/mm2
Рере (2016)	Can MRI/TRUS fusion targeted biopsy replace saturation prostate biopsy in the re- evaluation of men in active surveillance?	MRI protocol does not satisfy the following criteria - diffusion weighted, contrast enhanced, at least 1.5T and b value of at least 800s/mm2
Рере (2017)	Confirmatory biopsy of men under active surveillance: extended versus saturation versus multiparametric magnetic resonance imaging/transrectal ultrasound fusion prostate biopsy	MRI protocol does not satisfy the following criteria - diffusion weighted, contrast enhanced, at least 1.5T and b value of at least 800s/mm2
Ploussard (2011)	Prostate cancer antigen 3 score accurately predicts tumour volume and might help in selecting prostate cancer patients for active surveillance	Study does not contain any relevant index tests
Ploussard (2013)	Detailed biopsy pathologic features as predictive factors for initial reclassification in prostate cancer patients eligible for active surveillance	Study does not contain any relevant index tests
Pokorny (2014)	Prospective study of diagnostic accuracy comparing prostate cancer detection by transrectal ultrasound-guided biopsy versus magnetic resonance (MR) imaging with subsequent mr-guided biopsy in men without previous prostate biopsies	Does not contain a population with low risk or intermediate cancer
Presti (1996)	Prediction of focal extracapsular extension at radical prostatectomy: Relative merit of transrectal ultrasound, endorectal magnetic resonance imaging, prostate specific antigen, prostate specific antigen density, and systematic biopsy	MRI protocol does not satisfy the following criteria - diffusion weighted, contrast enhanced, at least 1.5T and b value of at least 800s/mm2
Puech (2013)	Prostate cancer diagnosis : Multiparametric mr-targeted biopsy with cognitive and transrectal us-mr fusion guidance versus systematic biopsy-prospective multicenter study	Does not contain a population with low risk or intermediate cancer
Radtke (2016)	Further reduction of disqualification rates by additional MRI-targeted biopsy with transperineal saturation biopsy compared with standard 12-core systematic biopsies for the selection of prostate cancer patients for active surveillance	Not possible to calculate a 2x2 table from data presented in the study

Short Title	Title	Reason for Exclusion
Short Title		Reason for Exclusion
Radtke (2016)	Reduced disqualification rates when MRI- targeted transperineal fusion biopsies are used instead of standard 12-core systematic biopsies for selection of prostate cancer patients for active surveillance	Duplicate reference
Raventos (2010)	Preoperative prediction of pathologically insignificant prostate cancer in radical prostatectomy specimens: the role of prostate volume and the number of positive cores	Study does not contain any relevant index tests
Recabal (2016)	The Efficacy of Multiparametric Magnetic Resonance Imaging and Magnetic Resonance Imaging Targeted Biopsy in Risk Classification for Patients with Prostate Cancer on Active Surveillance	Not possible to calculate a 2x2 table from data presented in the study
Renard-Penna (2017)	Role of prostate MRI, TRUS fusion biopsies and new markers in the diagnostic strategy of prostate cancer	Study not reported in English
Rosenkrantz (2012)	Prostate cancer foci detected on multiparametric magnetic resonance imaging are histologically distinct from those not detected	No reference standard
Rosenkrantz (2013)	Utility of diffusional kurtosis imaging as a marker of adverse pathologic outcomes among prostate cancer active surveillance candidates undergoing radical prostatectomy	No reference standard
Russo (2015)	Detection of prostate cancer index lesions with multiparametric magnetic resonance imaging (mp-MRI) using whole-mount histological sections as the reference standard	Reference standard in study does not match that specified in protocol
Sahibzada (2016)	Validating multiparametric MRI for diagnosis and monitoring of prostate cancer in patients for active surveillance	MRI protocol does not satisfy the following criteria - diffusion weighted, contrast enhanced, at least 1.5T and b value of at least 800s/mm2
Satasivam (2016)	Can Confirmatory Biopsy be Omitted in Patients with Prostate Cancer Favorable Diagnostic Features on Active Surveillance?	MRI protocol does not satisfy the following criteria - diffusion weighted, contrast enhanced, at least 1.5T and b value of at least 800s/mm2
Schoots (2015)	Magnetic resonance imaging in active surveillance of prostate cancer: A systematic review	Systematic review- no additional articles identified for inclusion in this review
Schoots (2015)	Magnetic Resonance Imaging-targeted Biopsy May Enhance the Diagnostic Accuracy of Significant Prostate Cancer Detection Compared to Standard	Study population is biopsy naive

Short Title	7:41	Dessen for Evolusion
Short little	Title	Reason for Exclusion
	Transrectal Ultrasound-guided Biopsy: A Systematic Review and Meta-analysis	
Schoots (2017)	Role of MRI in low-risk prostate cancer: Finding the Wolf in sheep's clothing or the sheep in Wolf's clothing?	Review article but not a systematic review
Schulman (2017)	The Contemporary Role of Multiparametric Magnetic Resonance Imaging in Active Surveillance for Prostate Cancer	Systematic review- no additional articles identified for inclusion in this review
Scott (2015)	Is transperineal prostate biopsy more accurate than transrectal biopsy in determining final Gleason score and clinical risk category? A comparative analysis	Not a relevant study design (crosssectional study)
Scott (2017)	The role of magnetic resonance image guided prostate biopsy in stratifying men for risk of extracapsular extension at radical prostatectomy	Conference abstract
Siddiqui (2013)	Magnetic resonance imaging/ultrasound- fusion biopsy significantly upgrades prostate cancer versus systematic 12-core transrectal ultrasound biopsy	Included a mixed population of suspected prostate cancer and proven prostate cancer with no sub group analysis
Siddiqui (2015)	Comparison of MR/ultrasound fusion-guided biopsy with ultrasound-guided biopsy for the diagnosis of prostate cancer	MRI protocol does not satisfy the following criteria - diffusion weighted, contrast enhanced, at least 1.5T and b value of at least 800s/mm2
Siddiqui (2015)	Clinical implications of a multiparametric magnetic resonance imaging based nomogram applied to prostate cancer active surveillance	Study does not contain any relevant index tests Assessing a nomogram
Simmons (2014)	The PICTURE study - prostate imaging (multi-parametric MRI and Prostate HistoScanningTM) compared to transperineal ultrasound guided biopsy for significant prostate cancer risk evaluation	Does not contain a population with low risk or intermediate cancer
Starobinets (2017)	Characterization and stratification of prostate lesions based on comprehensive multiparametric MRI using detailed whole- mount histopathology as a reference standard	Conference abstract
Syer (2017)	The diagnostic accuracy of high b-value diffusion- and T2-weighted imaging for the detection of prostate cancer: a meta- analysis	Does not contain a population with low risk or intermediate cancer
Taira (2013)	Transperineal template-guided mapping biopsy as a staging procedure to select patients best suited for active surveillance	Study does not contain any

Chart Title	Title	Dessen for Evolusion
Short Title	Title	Reason for Exclusion relevant index tests
Tan (2015)	Characteristics of detected and missed prostate cancer foci on 3-T multiparametric MRI using an endorectal coil correlated with whole-mount thin-section histopathology	Does not contain a population with low risk or intermediate cancer Mixed cancer populations
Thestrup (2016)	Biparametric versus multiparametric MRI in the diagnosis of prostate cancer	Reference standard in study does not match that specified in protocol
Thoeny (2014)	Metastases in normal-sized pelvic lymph nodes: detection with diffusion-weighted MR imaging	Not a relevant study design (crosssectional study) Non randomised control trial
Thompson (2015)	Medium-term oncological outcomes for extended vs saturation biopsy and transrectal vs transperineal biopsy in active surveillance for prostate cancer	Not possible to calculate a 2x2 table from data presented in the study
Toner (2015)	Magnetic resonance imaging for prostate cancer: Comparative studies including radical prostatectomy specimens and template transperineal biopsy	Systematic review- no additional articles identified for inclusion in this review
Toner (2017)	Multiparametric magnetic resonance imaging for prostate cancer-a comparative study including radical prostatectomy specimens	Not a relevant study design (crosssectional study) Comparative study
Tosoian (2016)	Active Surveillance of Prostate Cancer: Use, Outcomes, Imaging, and Diagnostic Tools	Review article but not a systematic review
Tran (2017)	Magnetic Resonance Imaging-Ultrasound Fusion Biopsy During Prostate Cancer Active Surveillance	Reference standard in study does not match that specified in protocol
Tsivian (2017)	Assessing clinically significant prostate cancer: Diagnostic properties of multiparametric magnetic resonance imaging compared to three-dimensional transperineal template mapping histopathology	Does not contain a population of people with suspected/low risk/intermediate prostate cancer
Turkbey (2010)	Prostate cancer: Value of multiparametric MR imaging at 3 T for detection - Histopathologic correlation	MRI protocol does not satisfy the following criteria - diffusion weighted, contrast enhanced, at least 1.5T and b value of at least 800s/mm2

Short Title	Title	Reason for Exclusion
van As (2009)	A Study of Diffusion-Weighted Magnetic Resonance Imaging in Men with Untreated Localised Prostate Cancer on Active Surveillance	Not possible to calculate a 2x2 table from data presented in the study
Vargas (2011)	Diffusion-weighted endorectal MR imaging at 3 T for prostate cancer: Tumor detection and assessment of aggressiveness	Not possible to calculate a 2x2 table from data presented in the study Comparison was between 2 readers and did not provide values for 2x2 calculations
Vargas (2012)	Magnetic resonance imaging for predicting prostate biopsy findings in patients considered for active surveillance of clinically low risk prostate cancer	Does not contain a population with low risk or intermediate cancer
Vargas (2012)	Performance characteristics of MR imaging in the evaluation of clinically low-risk prostate cancer: A prospective study	Not possible to calculate a 2x2 table from data presented in the study
Viana (2017)	The accuracy and validation of multiparametric magnetic resonance imaging (MPMRI) using PI-RADS V2 in disease upgrading on re-biopsy among patients with low-risk prostate cancer on active surveillance (AS)-a Brazilian perspective	Conference abstract
von Below (2017)	Additional value of magnetic resonance- targeted biopsies to standard transrectal ultrasound-guided biopsies for detection of clinically significant prostate cancer	MRI protocol does not satisfy the following criteria - diffusion weighted, contrast enhanced, at least 1.5T and b value of at least 800s/mm2 Does not give details of the b values
Vos (2016)	Role of serial multiparametric magnetic resonance imaging in prostate cancer active surveillance	MRI protocol does not satisfy the following criteria - diffusion weighted, contrast enhanced, at least 1.5T and b value of at least 800s/mm2
Wang (2017)	Determination of the Role of Negative Magnetic Resonance Imaging of the Prostate in Clinical Practice: Is Biopsy Still Necessary?	Does not contain a population with low risk or intermediate cancer
Washington (2012)	Transrectal ultrasonography-guided biopsy does not reliably identify dominant cancer location in men with low-risk prostate cancer	Restrospective study looking at participants before their follow up MRI or Biopsy

Short Title	Title	Reason for Exclusion
Woo (2018)	Diagnostic Performance of Magnetic Resonance Imaging for the Detection of Bone Metastasis in Prostate Cancer: A Systematic Review and Meta-analysis	Study populaton have high risk prostate cancer
Yoo (2018)	A novel biopsy-related parameter derived from location and relationship of positive cores on standard 12-core trans-rectal ultrasound-guided prostate biopsy: a useful parameter for predicting tumor volume compared to number of positive cores	Study not investigating progression or restaging of participants
Yoshida (2015)	Information of prostate biopsy positive core: does it affect MR detection of prostate cancer on using 3T-MRI?	Not possible to calculate a 2x2 table from data presented in the study
Zakian (2016)	Prostate MRSI predicts outcome in radical prostatectomy patients	Study population unclear
Zhang (2007)	Role of Endorectal Coil Magnetic Resonance Imaging in Treatment of Patients with Prostate Cancer and in Determining Radical Prostatectomy Surgical Margin Status: Report of a Single Surgeon's Practice	Study does not contain any relevant index tests

Economic studies

Short Title	Title	Reason for exclusion
Venderink et al. 2017	Cost-Effectiveness Comparison of Imaging-Guided Prostate Biopsy Techniques: Systematic Transrectal Ultrasound, Direct In-Bore MRI, and Image Fusion	Not using the trans-perineal mapping biopsy as a reference
Willis et al 2015	A review of economic evaluations of diagnostic strategies using imaging in men at risk of prostate cancer	Review reporting already identified studies
Pahwa et al 2017	Cost-effectiveness of MR Imaging- guided Strategies for Detection of Prostate Cancer in Biopsy-Naive Men	Not using the trans-perineal mapping biopsy as a reference
Loeb et al 2017	Active Surveillance Versus Watchful Waiting for Localized Prostate Cancer: A Model to Inform Decisions	Men diagnosed with localised PC. Not using the trans-perineal mapping biopsy as a reference
Gordon et al 2017	Cost-effectiveness analysis of multiparametric MRI with increased active surveillance for low-risk prostate cancer in Australia	Men diagnosed with localised PC. Not using the trans-perineal mapping biopsy as a reference
Do Rooij et al 2014	Cost-effectiveness of magnetic resonance (MR) imaging and MR- guided targeted biopsy versus systematic transrectal ultrasound- guided biopsy in diagnosing prostate	Not using the trans-perineal mapping biopsy as a reference

Short Title	Title	Reason for exclusion
	cancer: a modelling study from a health care perspective	
Cerantola et al 2016	Cost-effectiveness of multiparametric magnetic resonance imaging and targeted biopsy in diagnosing prostate cancer	Not using the trans-perineal mapping biopsy as a reference
Mowatt et al 2013	The diagnostic accuracy and cost- effectiveness of magnetic resonance spectroscopy and enhanced magnetic resonance imaging techniques in aiding the localisation of prostate abnormalities for biopsy: a systematic review and economic evaluation	Different population (patients with previous negative biopsy)
Hovels et al 2009	Cost-effectiveness of MR lymphography for the detection of lymph node metastases in patients with prostate cancer	population and comparator out of the scope (MR Lymphography for the Detection of Lymph Node Metastases in Patients with Prostate Cancer
Roth et al 2015	Cost-Effectiveness of a Biopsy-Based 8-Protein Prostate Cancer Prognostic Assay to Optimize Treatment Decision Making in Gleason 3 + 3 and 3 + 4 Early Stage Prostate Cancer	Comparators out of the scope (PCA3)
Faria et al 2018	Optimising the diagnosis of prostate cancer in the era of multiparametric magnetic resonance imaging: a cost- effectiveness analysis based on the Prostate MR Imaging Study (PROMIS)	different population: People suspected to be having prostate cancer
Nicholson et al 2015	The clinical effectiveness and cost- effectiveness of the PROGENSA prostate cancer antigen 3 assay and the Prostate Health Index in the diagnosis of prostate cancer: a systematic review and economic evaluation	Comparators out of the scope (PCA3)

Appendix H – References

Clinical studies - included

Barzell W E, Melamed M R, Cathcart P, Moore C M, Ahmed H U, and Emberton M (2012) Identifying candidates for active surveillance: An evaluation of the repeat biopsy strategy for men with favorable risk prostate cancer. Journal of Urology 188(3), 762-767

Chen K, Tay K J, Law Y M, Aydin H, Ho H, Cheng C, and Yuen J S. P (2017) Outcomes of combination MRI-targeted and transperineal template biopsy in restaging low-risk prostate cancer for active surveillance. Asian Journal of Urology,

Da Rosa , M R, Milot L, Sugar L, Vesprini D, Chung H, Loblaw A, Pond G R, Klotz L, and Haider M A (2015) A prospective comparison of MRI-US fused targeted biopsy versus systematic ultrasound-guided biopsy for detecting clinically significant prostate cancer in patients on active surveillance. Journal of Magnetic Resonance Imaging 41(1), 220-225

Feng T S, Sharif-Afshar A R, Smith S C, Miller J, Nguyen C, Li Q, Luthringer D, Li D, Saouaf R, and Kim H L (2015) Multiparametric magnetic resonance imaging localizes established extracapsular extension of prostate cancer. Urologic Oncology: Seminars and Original Investigations 33(3), 109

Pessoa R R, Viana P C, Mattedi R L, Guglielmetti G B, Cordeiro M D, Coelho R F, Nahas W C, and Srougi M (2017) Value of 3-Tesla multiparametric magnetic resonance imaging and targeted biopsy for improved risk stratification in patients considered for active surveillance. BJU International 119(4), 535-542

Clinical studies – excluded

A'Amar O M, Liou L, Rodriguez-Diaz E, De Las Morenas, A, and Bigio I J (2013) Comparison of elastic scattering spectroscopy with histology in ex vivo prostate glands: Potential application for optically guided biopsy and directed treatment. Lasers in Medical Science 28(5), 1323-1329

Abd-Alazeez Mohamed, Ahmed Hashim U, Arya Manit, Allen Clare, Dikaios Nikolaos, Freeman Alex, Emberton Mark, and Kirkham Alex (2014) Can multiparametric magnetic resonance imaging predict upgrading of transrectal ultrasound biopsy results at more definitive histology?. Urologic oncology 32(6), 741-7

Abd-Alazeez M, Kirkham A, Ahmed H U, Arya M, Anastasiadis E, Charman S C, Freeman A, and Emberton M (2014) Performance of multiparametric MRI in men at risk of prostate cancer before the first biopsy: A paired validating cohort study using template prostate mapping biopsies as the reference standard. Prostate Cancer and Prostatic Diseases 17(1), 40-46

Abd-Alazeez M, Ramachandran N, Dikaios N, Ahmed H U, Emberton M, Kirkham A, Arya M, Taylor S, Halligan S, and Punwani S (2015) Multiparametric MRI for detection of radiorecurrent prostate cancer: Added value of apparent diffusion coefficient maps and dynamic contrast-enhanced images. Prostate Cancer and Prostatic Diseases 18(2), 128-136

Abdi H, Pourmalek F, Zargar H, Walshe T, Harris A C, Chang S D, Eddy C, So A I, Gleave M E, Machan L, Goldenberg S L, and Black P C (2015) Multiparametric magnetic resonance imaging enhances detection of significant tumor in patients on active surveillance for prostate cancer. Urology 85(2), 423-428

Abdollah F, Novara G, Briganti A, Scattoni V, Raber M, Roscigno M, Suardi N, Gallina A, Artibani W, Ficarra V, Cestari A, Guazzoni G, Rigatti P, and Montorsi F (2011) Trans-rectal versus trans-perineal saturation rebiopsy of the prostate: Is there a difference in cancer detection rate?. Urology 77(4), 921-925

Abedi I, Tavakkoli M B, Rabbani M, Jabbari K, Sirous M, and Far G Y (2017) Multiparametric magnetic resonance imaging of prostate cancer: Association of quantitative magnetic resonance parameters with histopathologic findings. Iranian Journal of Radiology 14(3), e37844

Abouassaly R, Lane B R, and Jones J S (2008) Staging Saturation Biopsy in Patients with Prostate Cancer on Active Surveillance Protocol. Urology 71(4), 573-577

Abu V K (2011) The use of MRI scanning to triage patients. British Journal of Nursing 20(20), 1310-1314

Acar O, Esen T, Colakoglu B, Vural M, Onay A, Saglican Y, Turkbey B, and Rozanes I (2015) Multiparametric MRI guidance in first-time prostate biopsies: What is the real benefit?. Diagnostic and Interventional Radiology 21(4), 271-276

An J Y, Sidana A, Holzman S A, Baiocco J A, Mehralivand S, Choyke P L, Wood B J, Turkbey B, and Pinto P A (2018) Ruling out clinically significant prostate cancer with negative multi-parametric MRI. International Urology and Nephrology 50(1), 7-12

Anastasiadis E, Charman S C, Arumainayagam N, Sohaib A S, Allen C, Freeman A, Emberton M, and Ahmed H U (2015) What Burden of Prostate Cancer Can Radiologists Rule Out on Multiparametric Magnetic Resonance Imaging? A Sensitivity Analysis Based on Varying the Target Condition in Template Prostate Mapping Biopsies. Urology 86(3), 544-551

Arumainayagam N, Kumaar S, Ahmed H U, Moore C M, Payne H, Freeman A, Allen C, Kirkham A, and Emberton M (2010) Accuracy of multiparametric magnetic resonance imaging in detecting recurrent prostate cancer after radiotherapy. BJU International 106(7), 991-997

Arumainayagam N, Ahmed H U, Moore C M, Freeman A, Allen C, Sohaib S A, Kirkham A, Van Der Meulen , J , and Emberton M (2013) Multiparametric MR imaging for detection of clinically significant prostate cancer: A validation cohort study with transperineal template prostate mapping as the reference standard. Radiology 268(3), 761-769

Barnett C L, Auffenberg G B, Cheng Z, Yang F, Wang J, Wei J T, Miller D C, Montie J E, Mamawala M, and Denton B T (2017) Optimizing active surveillance strategies to balance the competing goals of early detection of grade progression and minimizing harm from biopsies. Cancer ,

Barrett Tristan, Patterson Andrew J, Koo Brendan C, Wadhwa Karan, Warren Anne Y, Doble Andrew, Gnanapragasam Vincent J, Kastner Christof, and Gallagher Ferdia A (2016) Targeted transperineal biopsy of the prostate has limited additional benefit over background cores for larger MRI-identified tumors. World journal of urology 34(4), 501-8

Barrett T, and Haider M A (2017) The emerging role of MRI in prostate cancer active surveillance and ongoing challenges. American Journal of Roentgenology 208(1), 131-139

Barzell W E, and Melamed M R (2007) Appropriate Patient Selection in the Focal Treatment of Prostate Cancer: The Role of Transperineal 3-Dimensional Pathologic Mapping of the Prostate-A 4-Year Experience. Urology 70(6 SUPPL. 1), S27-S35

Becker A S, Cornelius A, Reiner C S, Stocker D, Ulbrich E J, Barth B K, Mortezavi A, Eberli D, and Donati O F (2017) Direct comparison of PI-RADS version 2 and version 1 regarding interreader agreement and diagnostic accuracy for the detection of clinically significant prostate cancer. European Journal of Radiology 94, 58-63

Bittner N, Merrick G S, Butler W M, Bennett A, and Galbreath R W (2013) Incidence and pathological features of prostate cancer detected on transperineal template guided mapping biopsy after negative transrectal ultrasound guided biopsy. Journal of Urology 190(2), 509-514

Bjurlin M A, Mendhiratta N, Wysock J S, and Taneja S S (2016) Multiparametric MRI and targeted prostate biopsy: Improvements in cancer detection, localization, and risk assessment. Central European Journal of Urology 69(1), 9-18

Bladou F, Fogaing C, Levental M, Aronson S, Alameldin M, and Anidjar M (2017) Transrectal ultrasound-guided biopsy for prostate cancer detection: Systematic and/or magnetic-resonance imaging-targeted. Canadian Urological Association Journal 11(9), E330-E337

Boesen L, Noergaard N, Chabanova E, Logager V, Balslev I, Mikines K, and Thomsen H S (2015) Early experience with multiparametric magnetic resonance imaging-targeted biopsies under visual transrectal ultrasound guidance in patients suspicious for prostate cancer undergoing repeated biopsy. Scandinavian Journal of Urology 49(1), 25-34

Borkowetz A, Platzek I, Toma M, Laniado M, Baretton G, Froehner M, Koch R, Wirth M, and Zastrow S (2015) Comparison of systematic transrectal biopsy to transperineal magnetic resonance imaging/ultrasound-fusion biopsy for the diagnosis of prostate cancer. BJU International 116(6), 873-879

Borkowetz A, Zastrow S, Platzek I, Toma M, Froehner M, Koch R, and Wirth M (2015) Assessment of tumour aggressiveness in tranperineal mri/ultrasound-fusion biopsy in comparison to transrectal systematic prostate biopsy. Journal of urology. 193(4 suppl. 1), e596

Bosco C, Cozzi G, Kinsella J, Bianchi R, Acher P, Challacombe B, Popert R, Brown C, George G, Van Hemelrijck , M , and Cahill D (2016) Confirmatory biopsy for the assessment of prostate cancer in men considering active surveillance: Reference centre experience. ecancermedicalscience 10, 633

Brock Marko, von Bodman , Christian , Palisaar Juri, Becker Wolfgang, Martin-Seidel Philipp, and Noldus Joachim (2015) Detecting Prostate Cancer. Deutsches Arzteblatt international 112(37), 605-11

Brown L C, Gabe R, Hindley R G, Ahmed H U, Bosaily A E. S, Parker C, Cooper C, Oldroyd R, Kaplan R, Brown L, Rhian Gabe, Collaco-Moraes Y, Adusei , Ward , Stewart S, Mulrenan K T. C, Gardner H, Diaz-Montana C, Coyle C, Sculpher M, Faria R, David Guthrie, Chester J, Cowan R, Jewitt M, Ahmed H, Coe J, El-Shater Bosaily, A , Emberton M, Freeman A, Hung M, Jameson C, Kirkham A, Punwani S, Scott R, Hindley R, Edwards A, El-Mahallawi H, Peppercorn D, Smith J, Thrower A, Winkler M, Ansu K, Barwick T, Edwards S, Honeyfield L, Qazi N, Statton B, Stewart V, Temple E, Burns-Cox N, Burn P, Gordon K, Routley H, Maccormick A, Paterson D, Henderson A, Bernsten E, Casey R, Day D, Ghosh S, James J, McMillan P J, Russell G, Persad R, Ash-Miles J, Elmahdy M, Pandian S, Shiridzinomwa C, Sohail M, Treasure A, Ghei M, Conteh V, Harbin L, Katz R, Kumaradevan J, Trinidade A, Verjee A, Dudderidge T, Smart J, Rosario D, Catto J, Selem F, Shergill I, and Agarwal S (2015) PROMIS - Prostate MR imaging study: A paired validating cohort study evaluating the role of multi-parametric MRI in men with clinical suspicion of prostate cancer. Contemporary Clinical Trials 42, 26-40

Castellucci R, Altieri V M, Marchioni M, Castellan P, Pellegrini M, Alvarez-Maestro M, Sanchez-Gomez J, De Francesco, P, Ingrosso M, Tartaro A, and Tenaglia R L (2015) Magnetic resonance spectroscopic imaging 3T and prostate cancer: correlation with transperineal ultrasound guided prostate biopsy. Archivos espanoles de urologia 68(5), 493-501

Chen J, Yi X L, Jiang L X, Wang R, Zhao J G, Li Y H, and Hu B (2015) 3-tesla magnetic resonance imaging improves the prostate cancer detection rate in transrectral ultrasound-guided biopsy. Experimental and Therapeutic Medicine 9(1), 207-212

Chen K, Tay K J, Law Y M, Aydin H, Ho H, Cheng C, and Yuen J S. P (2017) Outcomes of combination MRI-targeted and transperineal template biopsy in restaging low-risk prostate cancer for active surveillance. Asian Journal of Urology,

Cool Dw, Romagnoli C, Izawa Ji, Chin J, Gardi L, Tessier D, Mercado A, Mandel J, Ward Ad, and Fenster A (2016) Comparison of prostate MRI-3D transrectal ultrasound fusion biopsy for first-time and repeat biopsy patients with previous atypical small acinar proliferation. Canadian urological association journal 10(9-10), 342-348

Di Franco, C A, Jallous H, Porru D, Giliberto G L, Cebrelli T, Tinelli C, and Rovereto B (2017) A retrospective comparison between transrectal and transperineal prostate biopsy in the detection of prostate cancer. Archivio Italiano di Urologia e Andrologia 89(1), 55-59

Dieffenbacher S C, Popeneciu I V, Radtke J P, Teber D, Hohenfellner M, Hadaschik B A, and Hatiboglu G (2017) Diagnostic accuracy of transperineal MRI fusion biopsy in comparison to transrectal biopsy with regard to incidental histopathological findings in transurethral resection of the prostate. Urologia Internationalis 99(2), 162-167

Dikaios N, Alkalbani J, Sidhu H S, Fujiwara T, Abd-Alazeez M, Kirkham A, Allen C, Ahmed H, Emberton M, Freeman A, Halligan S, Taylor S, Atkinson D, and Punwani S (2014) Logistic regression model for diagnosis of transition zone prostate cancer on multi-parametric MRI. European Radiology 25(2), 523-532

Dikaios N, Alkalbani J, Abd-Alazeez M, Sidhu H S, Kirkham A, Ahmed H U, Emberton M, Freeman A, Halligan S, Taylor S, Atkinson D, and Punwani S (2015) Zone-specific logistic regression models improve classification of prostate cancer on multi-parametric MRI. European Radiology 25(9), 2727-2737

Donaldson I, Hamid S, Barratt D, Hu Y, Rodell R, Villarini B, Bonmati E, Martin P, Hawkes D, McCartan N, Potyka I, Williams N, Brew-Graves C, Moore C, Emberton M, and Ahmed H (2017) The smarttarget biopsy trial: a prospective paired blinded trial with randomisation to compare visual-estimation and image-fusion targeted prostate biopsies. Journal of urology. Conference: 112th annual meeting of the american urological association, and AUA 2017. United states 197(4 Supplement 1), e425

Durand M, Jain M, Robinson B, Aronowitz E, El Douahy , Y , Leung R, Scherr D S, Ng A, Donzeau D, Amiel J, Spincemaille P, Villers A, and Ballon D J (2017) Magnetic resonance microscopy may enable distinction between normal histomorphological features and prostate cancer in the resected prostate gland. BJU International 119(3), 414-423

Elkhoury F F, Simopoulos D N, and Marks L S (2017) Targeted Prostate Biopsy in the Era of Active Surveillance. Urology,

Elkjaer M, Pedersen Bg, Andersen Mh, Hoyer S, and Borre M (2017) Multi-parametric magnetic resonance imaging and magnetic resonance guided biopsies at active surveillance inclusion selects prostate cancer patients for active treatment. Scandinavian journal of urology. Conference: 31st NUF meeting. Denmark 51(220), 18-19

El-Shater Bosaily, A, Parker C, Brown L C, Gabe R, Hindley R G, Kaplan R, Emberton M, Ahmed H U, and Group Promis (2015) PROMIS--Prostate MR imaging study: A paired validating cohort study evaluating the role of multi-parametric MRI in men with clinical suspicion of prostate cancer. Contemporary clinical trials 42, 26-40

Faiella Eliodoro, Santucci Domiziana, Greco Federico, Frauenfelder Giulia, Giacobbe Viola, Muto Giovanni, Zobel Bruno Beomonte, and Grasso Rosario Francesco (2018) Analysis of histological findings obtained combining US/mp-MRI fusion-guided biopsies with systematic US biopsies: mp-MRI role in prostate cancer detection and false negative. La Radiologia medica 123(2), 143-152

Felker E R, Lee-Felker S A, Feller J, Margolis D J, Lu D S, Princenthal R, May S, Cohen M, Huang J, Yoshida J, Greenwood B, Kim H J, and Raman S S (2016) In-bore magnetic resonance-guided transrectal biopsy for the detection of clinically significant prostate cancer. Abdominal Radiology 41(5), 954-962

Ferrari F S, Scorzelli A, Megliola A, Drudi F M, Trovarelli S, and Ponchietti R (2009) Realtime elastography in the diagnosis of prostate tumor. Journal of Ultrasound 12(1), 22-31

Ferriero M, Giacobbe A, Collura D, Papalia R, Guaglianone S, Muto G, Gallucci M, and Simone G (2016) Diagnostic performance of multiparametric MRI in prostate cancer: per core analysis of two prospective ultrasound/MRI fusion biopsy datasets. Journal of endourology. Conference: 34th world congress of endourology, and WCE 2016. South africa. Conference start: 20161108. Conference end: 20161112 30, A29-a30

Fusco R, Sansone M, Granata V, Setola S V, and Petrillo A (2017) A systematic review on multiparametric MR imaging in prostate cancer detection. Infectious Agents and Cancer 12(1), 57

Futterer J J, Briganti A, De Visschere, P, Emberton M, Giannarini G, Kirkham A, Taneja S S, Thoeny H, Villeirs G, and Villers A (2015) Can Clinically Significant Prostate Cancer Be Detected with Multiparametric Magnetic Resonance Imaging? A Systematic Review of the Literature. European Urology 68(6), 1045-1053

Garcia C, Winter M, Bergersen P, Woo H, and Chalasani V (2016) Transperineal versus transrectal prostate biopsy in prostate cancer detection: a systematic review with meta-analysis. BJU international. 117, 38

Garcia C, Winter M, Bergersen P, Woo H, and Chalasani V (2016) Does transperineal prostate biopsy reduce complications compared with transrectal biopsy? A systematic review and metaanalysis of randomised controlled trials. BJU international. 117, 68-69

Garcia Bennett, J, Vilanova J C, Guma Padro, J, Parada D, and Conejero A (2017) Evaluation of MR imaging-targeted biopsies of the prostate in biopsy-naive patients. A single centre study. Diagnostic and Interventional Imaging 98(10), 677-684

Gayet M, Van Der Aa, A, Beerlage H P, Schrier B P, Mulders P F. A, and Wijkstra H (2016) The value of magnetic resonance imaging and ultrasonography (MRI/US)-fusion biopsy platforms in prostate cancer detection: A systematic review. BJU International 117(3), 392-400

Gaziev G, Wadhwa K, Barrett T, Koo B C, Gallagher F A, Serrao E, Frey J, Seidenader J, Carmona L, Warren A, Gnanapragasam V, Doble A, and Kastner C (2016) Defining the learning curve for multiparametric magnetic resonance imaging (MRI) of the prostate using MRI-transrectal ultrasonography (TRUS) fusion-guided transperineal prostate biopsies as a validation tool. BJU International 117(1), 80-86

Gnanapragasam V J, Burling K, George A, Stearn S, Warren A, Barrett T, Koo B, Gallagher F A, Doble A, Kastner C, and Parker R A (2016) The Prostate Health Index adds predictive value to multi-parametric MRI in detecting significant prostate cancers in a repeat biopsy population. Scientific reports 6, 35364

Gomez-Iturriaga A, Casquero F, Lopez J I, Urresola A, Ezquerro A, Buscher D, Bilbao P, and Crook J (2017) Transperineal biopsies of MRI-detected aggressive index lesions in low- and intermediate-risk prostate cancer patients: Implications for treatment decision. Brachytherapy 16(1), 201-206

Gordetsky J B, Nix J W, and Rais-Bahrami S (2016) Perineural Invasion in Prostate Cancer Is More Frequently Detected by Multiparametric MRI Targeted Biopsy Compared With Standard Biopsy. The American journal of surgical pathology 40(4), 490-494

Grey A D. R, Chana M S, Popert R, Wolfe K, Liyanage S H, and Acher P L (2015) Diagnostic accuracy of magnetic resonance imaging (MRI) prostate imaging reporting and data system (PI-RADS) scoring in a transperineal prostate biopsy setting. BJU International 115(5), 728-735

Grummet J (2017) How to Biopsy: Transperineal Versus Transrectal, Saturation Versus Targeted, What's the Evidence?. Urologic Clinics of North America 44(4), 525-534

Habchi H, Bratan F, Paye A, Pagnoux G, Sanzalone T, Mege-Lechevallier F, Crouzet S, Colombel M, Rabilloud M, and Rouviere O (2014) Value of prostate multiparametric magnetic resonance imaging for predicting biopsy results in first or repeat biopsy. Clinical Radiology 69(3), e120-e128

Habibian David J, Liu Corinne C, Dao Alex, Kosinski Kaitlin E, and Katz Aaron E (2017) Imaging Characteristics of Prostate Cancer Patients Who Discontinued Active Surveillance on 3-T Multiparametric Prostate MRI. AJR. American journal of roentgenology 208(3), 564-569

Hakozaki Y, Matsushima H, Kumagai J, Murata T, Masuda T, Hirai Y, Oda M, Kawauchi N, Yokoyama M, and Homma Y (2017) A prospective study of magnetic resonance imaging and ultrasonography (MRI/US)-fusion targeted biopsy and concurrent systematic transperineal biopsy with the average of 18-cores to detect clinically significant prostate cancer. BMC Urology 17(1), 117

Hamoen E H. J, Hoeks C M. A, Somford D M, van Oort , I M, Vergunst H, Oddens J R, Smits G A, Bokhorst L P, Witjes J A, Rovers M M, Hulsbergen-van de Kaa, C A, and Barentsz J O (2018) Value of Serial Multiparametric Magnetic Resonance Imaging and Magnetic Resonance Imaging-guided Biopsies in Men with Low-risk Prostate Cancer on Active Surveillance After 1 Yr Follow-up. European Urology Focus ,

Hansen N, Patruno G, Wadhwa K, Gaziev G, Miano R, Barrett T, Gnanapragasam V, Doble A, Warren A, Bratt O, and Kastner C (2016) Magnetic Resonance and Ultrasound Image Fusion Supported Transperineal Prostate Biopsy Using the Ginsburg Protocol: Technique, Learning Points, and Biopsy Results. European Urology 70(2), 332-340

Hansen N L, Caglic I, Berman L H, Kastner C, Doble A, and Barrett T (2016) Multiparametric Prostate Magnetic Resonance Imaging and Cognitively Targeted Transperineal Biopsy in Patients With Previous Abdominoperineal Resection and Suspicion of Prostate Cancer. Urology 96, 8-14

Hansen N L, Kesch C, Barrett T, Koo B, Radtke J P, Bonekamp D, Schlemmer H P, Warren A Y, Wieczorek K, Hohenfellner M, Kastner C, and Hadaschik B (2017) Multicentre evaluation of targeted and systematic biopsies using magnetic resonance and ultrasound

image-fusion guided transperineal prostate biopsy in patients with a previous negative biopsy. BJU International 120(5), 631-638

Hansen N L, Koo B C, Warren A Y, Kastner C, and Barrett T (2017) Sub-differentiating equivocal PI-RADS-3 lesions in multiparametric magnetic resonance imaging of the prostate to improve cancer detection. European Journal of Radiology 95, 307-313

Hansford B G, Karademir I, Peng Y, Jiang Y, Karczmar G, Thomas S, Yousuf A, Antic T, Eggener S, and Oto A (2014) Dynamic contrast-enhanced MR imaging features of the normal central zone of the prostate. Academic Radiology 21(5), 569-577

Hausmann D, Aksoz N, von Hardenberg , J , Martini T, Westhoff N, Buettner S, Schoenberg S O, and Riffel P (2018) Prostate cancer detection among readers with different degree of experience using ultra-high b-value diffusion-weighted Imaging: Is a non-contrast protocol sufficient to detect significant cancer?. European Radiology 28(2), 869-876

Hauth E, Hohmuth H, Cozub-Poetica C, Bernand S, Beer M, and Jaeger H (2015) Multiparametric MRI of the prostate with three functional techniques in patients with PSA elevation before initial TRUS-guided biopsy. British Journal of Radiology 88(1054), 20150422

Hu Y, Ahmed H U, Carter T, Arumainayagam N, Lecornet E, Barzell W, Freeman A, Nevoux P, Hawkes D J, Villers A, Emberton M, and Barratt D C (2012) A biopsy simulation study to assess the accuracy of several transrectal ultrasonography (TRUS)-biopsy strategies compared with template prostate mapping biopsies in patients who have undergone radical prostatectomy. BJU International 110(6), 812-820

Isbarn H, Briganti A, De Visschere , P J, Futterer J J, Ghadjar P, Giannarini G, Ost P, Ploussard G, Sooriakumaran P, Surcel C I, van Oort , I M, Yossepowitch O, van den Bergh , and R C (2015) Systematic ultrasound-guided saturation and template biopsy of the prostate: indications and advantages of extended sampling. Archivos espanoles de urologia 68(3), 296-306

Ishioka J, Matsuoka Y, Itoh M, Inoue M, Kijima T, Yoshida S, Yokoyama M, Saito K, Kihara K, Fujii Y, Tanaka H, and Kimura T (2017) Computer-aided diagnosis of prostate cancer using a deep neural networks algorithm in prebiopsy multiparametric magnetic resonance imaging. Journal of urology. Conference: 112th annual meeting of the american urological association, and AUA 2017. United states 197(4 Supplement 1), e209

Jambor I, Kahkonen E, Taimen P, Merisaari H, Saunavaara J, Alanen K, Obsitnik B, Minn H, Lehotska V, and Aronen H J (2015) Prebiopsy multiparametric 3T prostate MRI in patients with elevated PSA, normal digital rectal examination, and no previous biopsy. Journal of Magnetic Resonance Imaging 41(5), 1394-1404

Javed S, Chadwick E, Edwards Aa, Beveridge S, Laing R, Bott S, Eden C, and Langley S (2014) Does prostate HistoScanning? play a role in detecting prostate cancer in routine clinical practice? Results from three independent studies. BJU international 114(4), 541-548

Jiang X, Zhang J, Tang J, Xu Z, Zhang W, Zhang Q, Guo H, and Zhou W (2016) Magnetic resonance imaging - Ultrasound fusion targeted biopsy outperforms standard approaches in detecting prostate cancer: A meta-analysis. Molecular and Clinical Oncology 5(2), 301-309

Jones T A, Radtke J P, Hadaschik B, and Marks L S (2016) Optimizing safety and accuracy of prostate biopsy. Current Opinion in Urology 26(5), 472-480

Jue J S, Barboza M P, Prakash N S, Venkatramani V, Sinha V R, Pavan N, Nahar B, Kanabur P, Ahdoot M, Dong Y, Satyanarayana R, Parekh D J, and Punnen S (2017) Reexamining Prostate-specific Antigen (PSA) Density: Defining the Optimal PSA Range and Patients for Using PSA Density to Predict Prostate Cancer Using Extended Template Biopsy. Urology 105, 123-128

Kamoi K, Okihara K, Ochiai A, Ukimura O, Mizutani Y, Kawauchi A, and Miki T (2008) The Utility of Transrectal Real-Time Elastography in the Diagnosis of Prostate Cancer. Ultrasound in Medicine and Biology 34(7), 1025-1032

Kanoun S, Walker P, Vrigneaud J-M, Depardon E, Barbier V, Humbert O, Moulin M, Crehange G, Cormier L, Loffroy R, Brunotte F, and Cochet A (2017) 18F-Choline Positron Emission Tomography/Computed Tomography and Multiparametric Magnetic Resonance Imaging for the Detection of Early Local Recurrence of Prostate Cancer Initially Treated by Radiation Therapy: comparison With Systematic 3-Dimensional Transperineal Mapping Biopsy. International journal of radiation oncology biology physics 97(5), 986-994

Kanthabalan A, Emberton M, and Ahmed H U (2014) Biopsy strategies for selecting patients for focal therapy for prostate cancer. Current Opinion in Urology 24(3), 209-217

Kanthabalan A, Abd-Alazeez M, Arya M, Allen C, Freeman A, Jameson C, Kirkham A, Mitra A V, Payne H, Punwani S, Ramachandran N, Walkden M, Emberton M, and Ahmed H U (2016) Transperineal Magnetic Resonance Imaging-targeted Biopsy versus Transperineal Template Prostate Mapping Biopsy in the Detection of Localised Radio-recurrent Prostate Cancer. Clinical Oncology 28(9), 568-576

Kapoor J, Lamb A D, and Murphy D G (2017) Re: Diagnostic Accuracy of Multi-parametric MRI and TRUS Biopsy in Prostate Cancer (PROMIS): A Paired Validating Confirmatory Study. European Urology 72(1), 151

Kasivisvanathan V, Dufour R, Moore C M, Ahmed H U, Abd-Alazeez M, Charman S C, Freeman A, Allen C, Kirkham A, Van Der Meulen , J , and Emberton M (2013) Transperineal magnetic resonance image targeted prostate biopsy versus transperineal template prostate biopsy in the detection of clinically significant prostate cancer. Journal of Urology 189(3), 860-866

Kawakami S, Okuno T, Yonese J, Igari T, Arai G, Fujii Y, Kageyama Y, Fukui I, and Kihara K (2007) Optimal Sampling Sites for Repeat Prostate Biopsy: A Recursive Partitioning Analysis of Three-Dimensional 26-Core Systematic Biopsy. European Urology 51(3), 675-683

Kravchick S, Lobik L, Cytron S, Kravchenko Y, Dor D B, and Peled R (2015) Patients with Persistently Elevated PSA and Negative Results of TRUS-Biopsy: Does 6-Month Treatment with Dutasteride can Indicate Candidates for Re-Biopsy. What is the Best of Saturation Schemes: Transrectal or Transperineal Approach?. Pathology and Oncology Research 21(4), 985-989

Kroenig M, Schaal K, Benndorf M, Soschynski M, Lenz P, Krauss T, Drendel V, Kayser G, Kurz P, Werner M, Wetterauer U, Schultze-Seemann W, Langer M, and Jilg C A (2016) Diagnostic Accuracy of Robot-Guided, Software Based Transperineal MRI/TRUS Fusion Biopsy of the Prostate in a High Risk Population of Previously Biopsy Negative Men. BioMed Research International 2016, 2384894

Lai W S, Zarzour J G, Gordetsky J B, and Rais-Bahrami S (2017) Co-registration of MRI and ultrasound: Accuracy of targeting based on radiology-pathology correlation. Translational Andrology and Urology 6(3), 406-412

Lane B R, Zippe C D, Abouassaly R, Schoenfield L, Magi-Galluzzi C, and Jones J S (2008) Saturation Technique Does Not Decrease Cancer Detection During Followup After Initial Prostate Biopsy. Journal of Urology 179(5), 1746-1750

Le J D, Huang J, and Marks L S (2014) Targeted prostate biopsy: Value of multiparametric magnetic resonance imaging in detection of localized cancer. Asian Journal of Andrology 16(4), 522-529

Lebovici A, Sfrangeu S A, Caraiani C, Lucan C, Suciu M, Elec F, Iacob G, and Buruian M (2015) Value of Endorectal MRI in Romanian Men for High Risk of Prostate Cancer: MRI Findings Compared with Saturation Biopsy. Chirurgia (Bucharest, and Romania : 1990) 110(3), 262-267

Lee D H, Nam J K, Park S W, Lee S S, Han J Y, Lee S D, Lee J W, and Chung M K (2016) Visually estimated MRI targeted prostate biopsy could improve the detection of significant prostate cancer in patients with a PSA level <10 ng/mL. Yonsei Medical Journal 57(3), 565-571

Lee Hakmin, Kim Chan Kyo, Park Byung Kwan, Sung Hyun Hwan, Han Deok Hyun, Jeon Hwang Gyun, Jeong Byong Chang, Seo Seong II, Jeon Seong Soo, Choi Han Yong, and Lee Hyun Moo (2017) Accuracy of preoperative multiparametric magnetic resonance imaging for prediction of unfavorable pathology in patients with localized prostate cancer undergoing radical prostatectomy. World journal of urology 35(6), 929-934

Lee D H, Nam J K, Lee S S, Han J Y, Lee J W, Chung M K, and Park S W (2017) Comparison of multiparametric and biparametric MRI in first round cognitive targeted prostate biopsy in patients with PSA levels under 10 ng/mL. Yonsei Medical Journal 58(5), 994-999

Li Y H, Elshafei A, Li J, Gong M, Susan L, Fareed K, and Jones J S (2014) Transrectal saturation technique may improve cancer detection as an initial prostate biopsy strategy in men with prostate-specific antigen <10 ng/ml. European Urology 65(6), 1178-1183

Linder B J, Frank I, Umbreit E C, Shimko M S, Fernandez N, Rangel L J, and Karnes R J (2013) Standard and saturation transrectal prostate biopsy techniques are equally accurate among prostate cancer active surveillance candidates. International Journal of Urology 20(9), 860-864

Lu A J, Syed J S, Nguyen K A, Nawaf C B, Rosoff J, Spektor M, Levi A, Humphrey P A, Weinreb J C, Schulam P G, and Sprenkle P C (2017) Negative Multiparametric Magnetic Resonance Imaging of the Prostate Predicts Absence of Clinically Significant Prostate Cancer on 12-Core Template Prostate Biopsy. Urology 105, 118-122

Ma T M, Tosoian J J, Schaeffer E M, Landis P, Wolf S, Macura K J, Epstein J I, Mamawala M, and Carter H B (2017) The Role of Multiparametric Magnetic Resonance Imaging/Ultrasound Fusion Biopsy in Active Surveillance. European Urology 71(2), 174-180

Mabjeesh N J, Lidawi G, Chen J, German L, and Matzkin H (2012) High detection rate of significant prostate tumours in anterior zones using transperineal ultrasound-guided template saturation biopsy. BJU International 110(7), 993-997

Mariotti G C, Falsarella P M, Garcia R G, Queiroz M R. G, Lemos G C, and Baroni R H (2018) Incremental diagnostic value of targeted biopsy using MP-MRI-TRUS fusion versus 14-fragments prostatic biopsy: a prospective controlled study. European Radiology 28(1), 11-16

Marra G, Eldred-Evans D, Challacombe B, Van Hemelrijck , M , Polson A, Pomplun S, Foster C S, Brown C, Cahill D, Gontero P, Popert R, and Muir G (2017) Pathological concordance between prostate biopsies and radical prostatectomy using transperineal sector mapping biopsies: Validation and comparison with transrectal biopsies. Urologia Internationalis 99(2), 168-176

Martorana E, Pirola G M, Scialpi M, Micali S, Iseppi A, Bonetti L R, Kaleci S, Torricelli P, and Bianchi G (2017) Lesion volume predicts prostate cancer risk and aggressiveness: validation of its value alone and matched with prostate imaging reporting and data system score. BJU International 120(1), 92-103

McCammack K C, Schenker-Ahmed N M, White N S, Best S R, Marks R M, Heimbigner J, Kane C J, Parsons J K, Kuperman J M, Bartsch H, Desikan R S, Rakow-Penner R A, Liss M A, Margolis D J. A, Raman S S, Shabaik A, Dale A M, and Karow D S (2016) Restriction spectrum imaging improves MRI-based prostate cancer detection. Abdominal Radiology 41(5), 946-953

Merrick G S, Delatore A, Butler W M, Bennett A, Fiano R, Anderson R, and Adamovich E (2017) Transperineal template-guided mapping biopsy identifies pathologic differences between very-low-risk and low-risk prostate cancer: Implications for active surveillance. American Journal of Clinical Oncology: Cancer Clinical Trials 40(1), 53-59

Merrick Gregory S, Galbreath Robert W, Bennett Abbey, Butler Wayne M, and Amamovich Edward (2017) Incidence, grade and distribution of prostate cancer following transperineal template-guided mapping biopsy in patients with atypical small acinar proliferation. World journal of urology 35(7), 1009-1013

Miakhil I, Macneal P, Sadien I, Yeong Tt, Larner T, Kommu S, Lockett C, Garnett S, and Rimington P (2017) Predictive value of multiparameteric MRI (MP-MRI) for the detection of prostate cancer using 12-core trus-guided prostate biopsy-a United Kingdom multicenter study. Journal of urology. Conference: 112th annual meeting of the american urological association, and AUA 2017. United states 197(4 Supplement 1), e484-e485

Miano R, De Nunzio, C, Kim F J, Rocco B, Gontero P, Vicentini C, Micali S, Oderda M, Masciovecchio S, and Asimakopoulos A D (2014) Transperineal versus transrectal prostate biopsy for predicting the final laterality of prostate cancer: Are they reliable enough to select patients for focal therapy? Results from a multicenter international study. International Braz J Urol 40(1), 16-22

Moldovan P C, Van den Broeck, T, Sylvester R, Marconi L, Bellmunt J, van den Bergh, R C N, Bolla M, Briers E, Cumberbatch M G, Fossati N, Gross T, Henry A M, Joniau S, van der Kwast, T H, Matveev V B, van der Poel, H G, De Santis, M, Schoots I G, Wiegel T, Yuan C Y, Cornford P, Mottet N, Lam T B, and Rouviere O (2017) What Is the Negative Predictive Value of Multiparametric Magnetic Resonance Imaging in Excluding Prostate Cancer at Biopsy? A Systematic Review and Meta-analysis from the European Association of Urology Prostate Cancer Guidelines Panel. European Urology 72(2), 250-266

Monni F, Fontanella P, Grasso A, Wiklund P, Ou Y C, Randazzo M, Rocco B, Montanari E, and Bianchi G (2017) Magnetic resonance imaging in prostate cancer detection and management: A systematic review. Minerva Urologica e Nefrologica 69(6), 567-578

Moore C M, Robertson N L, Arsanious N, Middleton T, Villers A, Klotz L, Taneja S S, and Emberton M (2013) Image-guided prostate biopsy using magnetic resonance imagingderived targets: A systematic review. European Urology 63(1), 125-140

Mukherjee A, Morton S, Fraser S, Salmond J, Baxter G, and Leung H Y (2014) Magnetic resonance imaging-directed transperineal limited-mapping prostatic biopsies to diagnose prostate cancer: A scottish experience. Scottish Medical Journal 59(4), 204-208

Muthigi A, George Ak, Sidana A, Kongnyuy M, Simon R, Moreno V, Merino Mj, Choyke Pl, Turkbey B, Wood Bj, and Pinto Pa (2017) Missing the Mark: prostate Cancer Upgrading by Systematic Biopsy over Magnetic Resonance Imaging/Transrectal Ultrasound Fusion Biopsy. Journal of urology 197(2), 327-334 Nakai Y, Tanaka N, Anai S, Miyake M, Hori S, Tatsumi Y, Morizawa Y, Fujii T, Konishi N, and Fujimoto K (2017) Transperineal template-guided saturation biopsy aimed at sampling one core for each milliliter of prostate volume: 103 cases requiring repeat prostate biopsy. BMC Urology 17(1), 1-6

Numao N, Kawakami S, Yokoyama M, Yonese J, Arisawa C, Ishikawa Y, Ando M, Fukui I, and Kihara K (2007) Improved Accuracy in Predicting the Presence of Gleason Pattern 4/5 Prostate Cancer by Three-Dimensional 26-Core Systematic Biopsy. European Urology 52(6), 1663-1669

Oberlin D T, Casalino D D, Miller F H, Matulewicz R S, Perry K T, Nadler R B, Kundu S, Catalona W J, and Meeks J J (2016) Diagnostic Value of Guided Biopsies: Fusion and Cognitive-registration Magnetic Resonance Imaging Versus Conventional Ultrasound Biopsy of the Prostate. Urology 92, 75-79

Ong W L, Weerakoon M, Huang S, Paul E, Lawrentschuk N, Frydenberg M, Moon D, Murphy D, and Grummet J (2015) Transperineal biopsy prostate cancer detection in first biopsy and repeat biopsy after negative transrectal ultrasound-guided biopsy: The Victorian Transperineal Biopsy Collaboration experience. BJU International 116(4), 568-576

Orczyk C, Peng Hu Y, Gibson E, El-Shater Bosaily A, Kirkham A, Punwani S, Brown L, Bonmati E, Coraco-Moraes Y, Ward K, Kaplan R, Barratt D, Emberton M, and Ahmed Hu (2017) Should we aim for the centre of an MRI prostate lesion? Correlation between MP-MRI and 3-dimensional 5mm transperineal prostate mapping biopsies from the promis trial. Journal of urology. Conference: 112th annual meeting of the american urological association, and AUA 2017. United states 197(4 Supplement 1), e486

Pal R P, Elmussareh M, Chanawani M, and Khan M A (2012) The role of a standardized 36 core template-assisted transperineal prostate biopsy technique in patients with previously negative transrectal ultrasonography-guided prostate biopsies. BJU International 109(3), 367-371

Pepe P, and Aragona F (2011) Does an inflammatory pattern at primary biopsy suggest a lower risk for prostate cancer at repeated saturation prostate biopsy?. Urologia Internationalis 87(2), 171-174

Pepe P, Pennisi M, and Fraggetta F (2015) Anterior prostate biopsy at initial and repeat evaluation: is it useful to detect significant prostate cancer?. International braz j urol : official journal of the Brazilian Society of Urology 41(5), 844-848

Pepe P, Garufi A, Priolo G, and Pennisi M (2015) Can 3-tesla pelvic phased-array multiparametric MRI avoid unnecessary repeat prostate biopsy in patients with PSA < 10 ng/mL?. Clinical Genitourinary Cancer 13(1), e27-e30

Pepe P, Garufi A, Priolo G, and Pennisi M (2016) Can MRI/TRUS fusion targeted biopsy replace saturation prostate biopsy in the re-evaluation of men in active surveillance?. World journal of urology 34(9), 1249-1253

Pepe Pietro, Cimino Sebastiano, Garufi Antonio, Priolo Giandomenico, Russo Giorgio Ivan, Giardina Raimondo, Reale Giulio, Barbera Michele, Panella Paolo, Pennisi Michele, and Morgia Giuseppe (2016) Detection rate for significant cancer at confirmatory biopsy in men enrolled in Active Surveillance protocol: 20 cores vs 30 cores vs MRI/TRUS fusion prostate biopsy. Archivio italiano di urologia, and andrologia : organo ufficiale [di] Societa italiana di ecografia urologica e nefrologica 88(4), 300-303

Pepe P, Cimino S, Garufi A, Priolo G, Russo G I, Giardina R, Reale G, Pennisi M, and Morgia G (2017) Confirmatory biopsy of men under active surveillance: extended versus saturation versus multiparametric magnetic resonance imaging/transrectal ultrasound fusion prostate biopsy. Scandinavian Journal of Urology 51(4), 260-263

Pepe P, Garufi A, Priolo G, and Pennisi M (2017) Transperineal Versus Transrectal MRI/TRUS Fusion Targeted Biopsy: Detection Rate of Clinically Significant Prostate Cancer. Clinical Genitourinary Cancer 15(1), e33-e36

Pepe P, Garufi A, Priolo G D, and Pennisi M (2017) Multiparametric MRI/TRUS fusion prostate biopsy: Advantages of a transperineal approach. Anticancer Research 37(6), 3291-3294

Pessoa R R, Viana P C, Mattedi R L, Guglielmetti G B, Cordeiro M D, Coelho R F, Nahas W C, and Srougi M (2017) Value of 3-Tesla multiparametric magnetic resonance imaging and targeted biopsy for improved risk stratification in patients considered for active surveillance. BJU International 119(4), 535-542

Pokharel S S, Patel N U, Garg K, La Rosa , F G, Arangua P, Jones C, and Crawford E D (2014) Multi-parametric MRI findings of transitional zone prostate cancers: correlation with 3-dimensional transperineal mapping biopsy. Abdominal Imaging ,

Raber M, Scattoni V, Gallina A, Freschi M, De Almeyda , E P, Girolamo V D, Montorsi F, and Rigatti P (2012) Does the transrectal ultrasound probe influence prostate cancer detection in patients undergoing an extended prostate biopsy scheme? Results of a large retrospective study. BJU International 109(5), 672-677

Radtke J P, Kuru T H, Boxler S, Alt C D, Popeneciu I V, Huettenbrink C, Klein T, Steinemann S, Bergstraesser C, Roethke M, Roth W, Schlemmer H P, Hohenfellner M, and Hadaschik B A (2015) Comparative Analysis of Transperineal Template Saturation Prostate Biopsy Versus Magnetic Resonance Imaging Targeted Biopsy with Magnetic Resonance Imaging-Ultrasound Fusion Guidance. Journal of Urology 193(1), 87-94

Radtke Jan P, Kuru Timur H, Boxler Silvan, Alt Celine D, Popeneciu Ionel V, Huettenbrink Clemens, Klein Tilman, Steinemann Sarah, Bergstraesser Claudia, Roethke Matthias, Roth Wilfried, Schlemmer Heinz-Peter, Hohenfellner Markus, and Hadaschik Boris A (2015) Comparative analysis of transperineal template saturation prostate biopsy versus magnetic resonance imaging targeted biopsy with magnetic resonance imaging-ultrasound fusion guidance. The Journal of urology 193(1), 87-94

Reis Leonardo O, Sanches Brunno C. F, de Mendonca , Gustavo Borges, Silva Daniel M, Aguiar Tiago, Menezes Ocivaldo P, and Billis Athanase (2015) Gleason underestimation is predicted by prostate biopsy core length. World journal of urology 33(6), 821-6

Robertson N L, Hu Y, Ahmed H U, Freeman A, Barratt D, and Emberton M (2014) Prostate cancer risk inflation as a consequence of image-targeted biopsy of the prostate: A computer simulation study. European Urology 65(3), 628-634

Russo F, Regge D, Armando E, Giannini V, Vignati A, Mazzetti S, Manfredi M, Bollito E, Correale L, and Porpiglia F (2015) Detection of prostate cancer index lesions with multiparametric magnetic resonance imaging (mp-MRI) using whole-mount histological sections as the reference standard. BJU International ,

Salami S S, Vira M A, Turkbey B, Fakhoury M, Yaskiv O, Villani R, Ben-Levi E, and Rastinehad A R (2014) Multiparametric magnetic resonance imaging outperforms the prostate cancer prevention trial risk calculator in predicting clinically significant prostate cancer. Cancer 120(18), 2876-2882

Scheltema M J, Chang J I, van den Bos, W, Bohm M, Delprado W, Gielchinsky I, de Reijke , T M, de la Rosette , J J, Siriwardana A R, Shnier R, and Stricker P D (2017) Preliminary Diagnostic Accuracy of Multiparametric Magnetic Resonance Imaging to Detect Residual Prostate Cancer Following Focal Therapy with Irreversible Electroporation. European Urology Focus ,

Schimmoller L, Blondin D, Arsov C, Rabenalt R, Albers P, Antoch G, and Quentin M (2016) MRI-guided in-bore biopsy: Differences between prostate cancer detection and localization in primary and secondary biopsy settings. American Journal of Roentgenology 206(1), 92-99

Schimmoller L, Quentin M, Blondin D, Dietzel F, Hiester A, Schleich C, Thomas C, Rabenalt R, Gabbert H E, Albers P, Antoch G, and Arsov C (2016) Targeted MRI-guided prostate biopsy: are two biopsy cores per MRI-lesion required?. European Radiology 26(11), 3858-3864

Schoots I G, Roobol M J, Nieboer D, Bangma C H, Steyerberg E W, and Hunink M G. M (2015) Magnetic Resonance Imaging-targeted Biopsy May Enhance the Diagnostic Accuracy of Significant Prostate Cancer Detection Compared to Standard Transrectal Ultrasound-guided Biopsy: A Systematic Review and Meta-analysis. European Urology 68(3), 438-450

Scott S, Samaratunga H, Chabert C, Breckenridge M, and Gianduzzo T (2015) Is transperineal prostate biopsy more accurate than transrectal biopsy in determining final Gleason score and clinical risk category? A comparative analysis. BJU International 116(Supplement 3), 26-30

Sheikh N, Wei C, Szewczyk-Bieda M, Campbell A, Memon S, Lang S, and Nabi G (2017) Combined T2 and diffusion-weighted MR imaging with template prostate biopsies in men suspected with prostate cancer but negative transrectal ultrasound-guided biopsies. World journal of urology 35(2), 213-220

Shen P F, Zhu Y C, Wei W R, Li Y Z, Yang J, Li Y T, Li D M, Wang J, and Zeng H (2012) The results of transperineal versus transrectal prostate biopsy: A systematic review and meta-analysis. Asian Journal of Andrology 14(2), 310-315

Shin T, Smyth T B, Ukimura O, Ahmadi N, de Castro Abreu, A L, Ohe C, Oishi M, Mimata H, and Gill I S (2018) Diagnostic accuracy of a five-point Likert scoring system for magnetic resonance imaging (MRI) evaluated according to results of MRI/ultrasonography image-fusion targeted biopsy of the prostate. BJU International 121(1), 77-83

Shoji S, Hiraiwa S, Endo J, Hashida K, Tomonaga T, Nakano M, Sugiyama T, Tajiri T, Terachi T, and Uchida T (2015) Manually controlled targeted prostate biopsy with real-time fusion imaging of multiparametric magnetic resonance imaging and transrectal ultrasound: An early experience. International Journal of Urology 22(2), 173-178

Shoji S, Hiraiwa S, Ogawa T, Kawakami M, Nakano M, Hashida K, Sato Y, Hasebe T, Uchida T, and Tajiri T (2017) Accuracy of real-time magnetic resonance imaging-transrectal ultrasound fusion image-guided transperineal target biopsy with needle tracking with a mechanical position-encoded stepper in detecting significant prostate cancer in biopsy-naive men. International Journal of Urology 24(4), 288-294

Shukla-Dave A, and Hricak H (2014) Role of MRI in prostate cancer detection. NMR in Biomedicine 27(1), 16-24

Sim J, Schieda N, Robertson Sj, Breau Rh, Morash C, Belanger Ec, and Flood Ta (2017) Evaluation of tumor morphologies at radical prostatectomy in high risk gleason score >9 prostate cancer diagnosed at trus-guided biopsy. Laboratory investigation. Conference: 106th annual meeting of the united states and canadian academy of pathology, and USCAP 2017. United states 97, 260a Sivaraman A, Sanchez-Salas R, Ahmed H U, Barret E, Cathala N, Mombet A, Uriburu Pizarro, F, Carneiro A, Doizi S, Galiano M, Rozet F, Prapotnich D, and Cathelineau X (2015) Clinical utility of transperineal template-guided mapping biopsy of the prostate after negative magnetic resonance imaging-guided transrectal biopsy. Urologic Oncology: Seminars and Original Investigations 33(7), 329

Taira A V, Merrick G S, Bennett A, Andreini H, Taubenslag W, Galbreath R W, Butler W M, Bittner N, and Adamovich E (2013) Transperineal template-guided mapping biopsy as a staging procedure to select patients best suited for active surveillance. American Journal of Clinical Oncology: Cancer Clinical Trials 36(2), 116-120

Takuma K, Mikio S, Masashi I, Nobufumi U, Hiromi H, Yushi H, and Yoshiyuki K (2012) Transperineal ultrasound-guided multiple core biopsy using template for patients with one or more previous negative biopsies: comparison with systematic 10-core biopsy. Urology 80(3 suppl. 1), S306-s307

Taneja Samir S (2017) Re: Diagnostic Accuracy of Multi-Parametric MRI and TRUS Biopsy in Prostate Cancer (PROMIS): A Paired Validating Confirmatory Study. The Journal of urology 198(1), 101-102

Tay Kae Jack, Cheng Christopher W. S, Lau Weber K. O, Khoo James, Thng Choon Hua, and Kwek Jin Wei (2017) Focal Therapy for Prostate Cancer with In-Bore MR-guided Focused Ultrasound: Two-Year Follow-up of a Phase I Trial-Complications and Functional Outcomes. Radiology 285(2), 620-628

Taymoorian K, Thomas A, Slowinski T, Khiabanchian M, Stephan C, Lein M, Deger S, Lenk S, Loening S A, and Fischer T (2007) Transrectal broadband-Doppler sonography with intravenous contrast medium administration for prostate imaging and biopsy in men with an elevated PSA value and previous negative biopsies. Anticancer Research 27(6 C), 4315-4320

Tewes Susanne, Peters Inga, Tiemeyer Ansgar, Peperhove Matti, Hartung Dagmar, Pertschy Stefanie, Kuczyk Markus A, Wacker Frank, and Hueper Katja (2017) Evaluation of MRI/Ultrasound Fusion-Guided Prostate Biopsy Using Transrectal and Transperineal Approaches. BioMed research international 2017, 2176471

Thestrup Karen Cecilie Duus, Logager Vibeke, Baslev Ingerd, Moller Jakob M, Hansen Rasmus Hvass, and Thomsen Henrik S (2016) Biparametric versus multiparametric MRI in the diagnosis of prostate cancer. Acta radiologica open 5(8), 2058460116663046

Thompson J E, Moses D, Shnier R, Brenner P, Delprado W, Ponsky L, Pulbrook M, Bohm M, Haynes A M, Hayen A, and Stricker P D (2014) Multiparametric magnetic resonance imaging guided diagnostic biopsy detects significant prostate cancer and could reduce unnecessary biopsies and over detection: A prospective study. Journal of Urology 192(1), 67-74

Thompson J, Shnier R, Moses D, Brenner P, Delprado W, Tran M, Ponsky L, Boehm M, Hayen A, and Stricker P (2015) Prospective study of pre-biopsy multiparametric magnetic resonance imaging (MP-MRI) compared to transperineal template mapping biopsy (TTMB) for detection of clinically significant prostate cancer: is it accurate enough to guide selection of men for biopsy?. Journal of urology. 193(4 suppl. 1), e959

Thompson J E, Hayen A, Landau A, Haynes A M, Kalapara A, Ischia J, Matthews J, Frydenberg M, and Stricker P D (2015) Medium-term oncological outcomes for extended vs saturation biopsy and transrectal vs transperineal biopsy in active surveillance for prostate cancer. BJU International 115(6), 884-891

Thompson J E, Van Leeuwen , P J, Moses D, Shnier R, Brenner P, Delprado W, Pulbrook M, Bohm M, Haynes A M, Hayen A, and Stricker P D (2016) The diagnostic performance of

multiparametric magnetic resonance imaging to detect significant prostate cancer. Journal of Urology 195(5), 1428-1435

Thompson J E, and Stricker P D (2017) Diagnostic accuracy of multi-parametric MRI and transrectal ultrasound-guided biopsy in prostate cancer. The Lancet 389(10071), 767-768

Ting F, Van Leeuwen , P J, Thompson J, Shnier R, Moses D, Delprado W, and Stricker P D (2016) Assessment of the Performance of Magnetic Resonance Imaging/Ultrasound Fusion Guided Prostate Biopsy against a Combined Targeted Plus Systematic Biopsy Approach Using 24-Core Transperineal Template Saturation Mapping Prostate Biopsy. Prostate Cancer 2016, 3794738

Toner L, Weerakoon M, Bolton D M, Ryan A, Katelaris N, and Lawrentschuk N (2015) Magnetic resonance imaging for prostate cancer: Comparative studies including radical prostatectomy specimens and template transperineal biopsy. Prostate International 3(4), 107-114

Tonttila Pp, Lantto J, Pääkkö E, Piippo U, Kauppila S, Lammentausta E, Ohtonen P, and Vaarala Mh (2016) Prebiopsy Multiparametric Magnetic Resonance Imaging for Prostate Cancer Diagnosis in Biopsy-naive Men with Suspected Prostate Cancer Based on Elevated Prostate-specific Antigen Values: results from a Randomized Prospective Blinded Controlled Trial. European urology 69(3), 419-425

Tran G N, Leapman M S, Nguyen H G, Cowan J E, Shinohara K, Westphalen A C, and Carroll P R (2017) Magnetic Resonance Imaging-Ultrasound Fusion Biopsy During Prostate Cancer Active Surveillance. European Urology 72(2), 275-281

Valerio M, McCartan N, Freeman A, Punwani S, Emberton M, and Ahmed H U (2015) Visually directed vs. software-based targeted biopsy compared to transperineal template mapping biopsy in the detection of clinically significant prostate cancer. Urologic Oncology: Seminars and Original Investigations 33(10), 424

Van Vugt , H A, Kranse R, Steyerberg E W, Van Der Poel , H G, Busstra M, Kil P, Oomens E H, De Jong , I J, Bangma C H, and Roobol M J (2012) Prospective validation of a risk calculator which calculates the probability of a positive prostate biopsy in a contemporary clinical cohort. European Journal of Cancer 48(12), 1809-1815

Volkin D, Turkbey B, Hoang A N, Rais-Bahrami S, Yerram N, Walton-Diaz A, Nix J W, Wood B J, Choyke P L, and Pinto P A (2014) Multiparametric magnetic resonance imaging (MRI) and subsequent MRI/ultrasonography fusion-guided biopsy increase the detection of anteriorly located prostate cancers. BJU International 114(6), E43-E49

Walton Diaz, A, Shakir N A, George A K, Rais-Bahrami S, Turkbey B, Rothwax J T, Stamatakis L, Hong C W, Siddiqui M M, Okoro C, Raskolnikov D, Su D, Shih J, Han H, Parnes H L, Merino M J, Simon R M, Wood B J, Choyke P L, and Pinto P A (2015) Use of serial multiparametric magnetic resonance imaging in the management of patients with prostate cancer on active surveillance. Urologic Oncology: Seminars and Original Investigations 33(5), 202e1-202e7

Wang R, Wang H, Zhao C, Hu J, Jiang Y, Tong Y, Liu T, Huang R, and Wang X (2015) Evaluation of multiparametric magnetic resonance imaging in detection and prediction of prostate cancer. PLoS ONE 10(6), e0130207

Wang Z, Schaefferkoetter J, Kok T, Stephenson M, Schneider E, Niaf E, Totman J, Townsend D, Thamboo T, and Chiong E (2017) Primary prostate cancer imaging with MP-MRI, PET/CT and PET/MRI with focus on localisation and grading. BJU international. Conference: individualised urological treatment, and UROFAIR 2017. Singapore 119, 4 Weaver J K, Kim E H, Vetter J M, Fowler K J, Siegel C L, and Andriole G L (2016) Presence of magnetic resonance imaging suspicious lesion predicts gleason 7 or greater prostate cancer in biopsy-naive patients. Urology 88, 119-124

Wegelin Olivier, Henken Kirsten R, Somford Diederik M, Breuking Frans A. M, Bosch Ruud J, van Swol , Christiaan F P, van Melick , and Harm H E (2016) An Ex Vivo Phantom Validation Study of an MRI-Transrectal Ultrasound Fusion Device for Targeted Prostate Biopsy. Journal of endourology 30(6), 685-91

Westhoff N, Siegel F P, Hausmann D, Polednik M, von Hardenberg , J , Michel M S, and Ritter M (2017) Precision of MRI/ultrasound-fusion biopsy in prostate cancer diagnosis: an ex vivo comparison of alternative biopsy techniques on prostate phantoms. World journal of urology 35(7), 1015-1022

Winter M, Garcia C, Bergersen P, Woo H, and Chalasani V (2013) A systematic review with metaanalysis of transrectal prostate biopsy versus transperineal prostate biopsy for detecting prostate cancer. BJU international. 112, 22

Wu L M, Yao Q Y, Zhu J, Lu Q, Suo S T, Liu Q, Xu J R, Chen X X, Haacke E M, and Hu J (2017) T2* mapping combined with conventional T2-weighted image for prostate cancer detection at 3.0T MRI: A multi-observer study. Acta Radiologica 58(1), 114-120

Wysock Js, Rosenkrantz Ab, Huang Wc, Stifelman Md, Lepor H, Deng Fm, Melamed J, and Taneja Ss (2014) A prospective, blinded comparison of magnetic resonance (MR) imagingultrasound fusion and visual estimation in the performance of MR-targeted prostate biopsy: the PROFUS trial. European urology 66(2), 343-351

Yaxley A J, Yaxley J W, Thangasamy I A, Ballard E, and Pokorny M R (2017) Comparison between target magnetic resonance imaging (MRI) in-gantry and cognitively directed transperineal or transrectal-guided prostate biopsies for Prostate Imaging-Reporting and Data System (PI-RADS) 3-5 MRI lesions. BJU International 120(Supplement 3), 43-50

Yoo Sangjun, Hong Jun Hyuk, Byun Seok-Soo, Lee Ji Youl, Chung Byung Ha, and Kim Choung-Soo (2017) Is suspicious upstaging on multiparametric magnetic resonance imaging useful in improving the reliability of Prostate Cancer Research International Active Surveillance (PRIAS) criteria? Use of the K-CaP registry. Urologic oncology 35(7), 459.e7-459.e13

Zhang Q, Wang W, Yang R, Zhang G, Zhang B, Li W, Huang H, and Guo H (2015) Freehand transperineal targeted prostate biopsy with real-time fusion imaging of multiparametric magnetic resonance imaging and transrectal ultrasound: single-center experience in China. International Urology and Nephrology,

Zhang Q, Wang W, Zhang B, Shi J, Fu Y, Li D, Guo S, Zhang S, Huang H, Jiang X, Zhou W, and Guo H (2017) Comparison of free-hand transperineal MP-MRI/TRUS fusion-guided biopsy with transperineal 12-core systematic biopsy for the diagnosis of prostate cancer: a single-center prospective study in China. International Urology and Nephrology 49(3), 439-448

Economic studies – excluded

Venderink W, Govers TM, de Rooij M, Fütterer JJ, Sedelaar JM. Cost-effectiveness comparison of imaging-guided prostate biopsy techniques: systematic transrectal ultrasound,

direct in-bore MRI, and image fusion. American Journal of Roentgenology. 2017 May;208(5):1058-63.

Willis SR, van der Meulen J, Valerio M, Miners A, Ahmed HU, Emberton M. A review of economic evaluations of diagnostic strategies using imaging in men at risk of prostate cancer. Current opinion in urology. 2015 Nov 1;25(6):483-9.

Pahwa S, Schiltz NK, Ponsky LE, Lu Z, Griswold MA, Gulani V. Cost-effectiveness of MR imaging–guided strategies for detection of prostate cancer in biopsy-naive men. Radiology. 2017 May 17;285(1):157-66.

Loeb S, Zhou Q, Siebert U, Rochau U, Jahn B, Mühlberger N, Carter HB, Lepor H, Braithwaite RS. Active surveillance versus watchful waiting for localized prostate cancer: a model to inform decisions. European urology. 2017 Dec 1;72(6):899-907.

Gordon LG, James R, Tuffaha HW, Lowe A, Yaxley J. Cost-effectiveness analysis of multiparametric MRI with increased active surveillance for low-risk prostate cancer in Australia. Journal of Magnetic Resonance Imaging. 2017 May 1;45(5):1304-15.

de Rooij M, Crienen S, Witjes JA, Barentsz JO, Rovers MM, Grutters JP. Cost-effectiveness of magnetic resonance (MR) imaging and MR-guided targeted biopsy versus systematic transrectal ultrasound–guided biopsy in diagnosing prostate cancer: a modelling study from a health care perspective. European urology. 2014 Sep 1;66(3):430-6.

Cerantola Y, Dragomir A, Tanguay S, Bladou F, Aprikian A, Kassouf W. Cost-effectiveness of multiparametric magnetic resonance imaging and targeted biopsy in diagnosing prostate cancer. InUrologic Oncology: Seminars and Original Investigations 2016 Mar 1 (Vol. 34, No. 3, pp. 119-e1). Elsevier.

Mowatt G, Scotland G, Boachie C, Cruickshank M, Ford JA, Fraser C, Kurban L, Lam TB, Padhani AR, Royle J, Scheenen TW. The diagnostic accuracy and cost-effectiveness of magnetic resonance spectroscopy and enhanced magnetic resonance imaging techniques in aiding the localisation of prostate abnormalities for biopsy: a systematic review and economic evaluation. Health technology assessment. 2013.

Hövels AM, Heesakkers RA, Adang EM, Barentsz JO, Jager GJ, Severens JL. Costeffectiveness of MR lymphography for the detection of lymph node metastases in patients with prostate cancer. Radiology. 2009 Sep;252(3):729-36.

Roth JA, Ramsey SD, Carlson JJ. Cost-effectiveness of a biopsy-based 8-protein prostate cancer prognostic assay to optimize treatment decision making in gleason 3+ 3 and 3+ 4 early stage prostate cancer. The oncologist. 2015 Dec 1;20(12):1355-64.

Faria R, Soares MO, Spackman E, Ahmed HU, Brown LC, Kaplan R, Emberton M, Sculpher MJ. Optimising the diagnosis of prostate cancer in the era of multiparametric magnetic resonance imaging: a cost-effectiveness analysis based on the Prostate MR Imaging Study (PROMIS). European urology. 2018 Jan 1;73(1):23-30.

Nicholson A, Mahon J, Boland A, Beale S, Dwan K, Fleeman N, Hockenhull J, Dundar Y. The clinical effectiveness and cost-effectiveness of the PROGENSA (R) prostate cancer antigen 3 assay and the Prostate Health Index in the diagnosis of prostate cancer: a systematic review and economic evaluation. Health Technol Assess. 2015 Oct 1;19(87):1-92.

Economic study - included

Patel S, Rongen JJ, Fütterer JJ, Boltyenkov A, Rovers MM. The Role of Multiparametric Magnetic Resonance Imaging in Active Surveillance for Men with Low-risk Prostate Cancer: A Cost-effectiveness Modeling Study. European Urology Oncology. 2018.

	opendix I– Research recommendations		
	What is the most clinically and cost effective pathway for excluding the clinically significant progression of prostate cancer in people with low to intermediate risk		
Question			
Population	People with low-to-intermediate risk prostate cancer		
Intervention	mpMRI, TRUS biopsy, transperineal biopsy		
Comparator	Transperineal template (mapping) biopsy		
Outcomes	Sensitivity Specificity		
	Positive and negative likelihood ratios		
	Adverse events		
	QoL measures		
Study design	Diagnostic cross sectional		
Potential criterion	Explanation		
Importance to patients, service users or the population	The committee agreed that active surveillance is an important option for people with low to intermediate risk prostate cancer, but that it was vital as part of that process to monitor people for clinically significant progression so that they can be offered timely radical treatment. It also commented that managing peoples anxieties and the impact that monitoring has on their quality of life are also key factors in monitoring for progression.		
Relevance to NICE guidance	Evidence in this area will enable future committees to make more concrete recommendations about frequency and type of monitoring that should be used.		
Current evidence base	The evidence used in the current guideline is reasonably poor. Few studies used a gold standard comparator (since this would not occur in a normal clinical pathway).		
Equality	No additional equality issues are envisaged relating to this study over and above those applying generally to vulnerable groups of people.		
Feasibility	There is a large enough population of people on surveillance and monitoring regimes, carrying out a trial in this areas should be		
	feasible		

Appendix I– Research recommendations