

Lyme disease: erythema migrans

This resource had been produced to support NICE's guideline on Lyme disease www.nice.org.uk/guidance/NG95



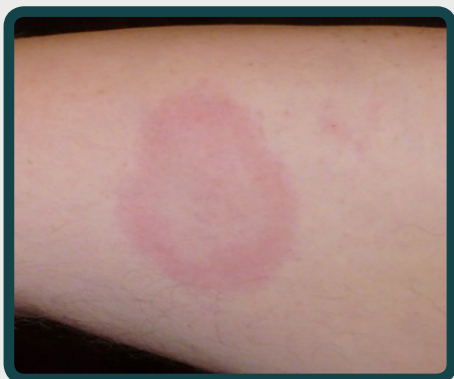

Figure 1. Small erythema migrans lesion on arm with a central clearing and 'bull's eye' (© LDA)



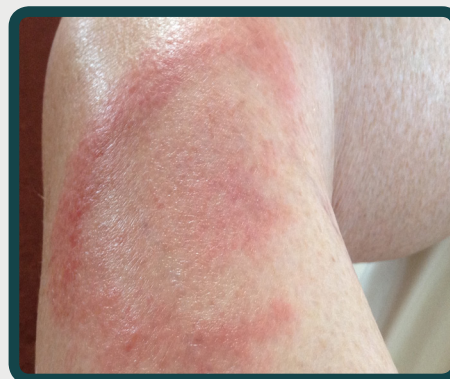

Figure 2. Large erythema migrans lesion on leg with a central clearing and 'bull's eye' (© LDA)



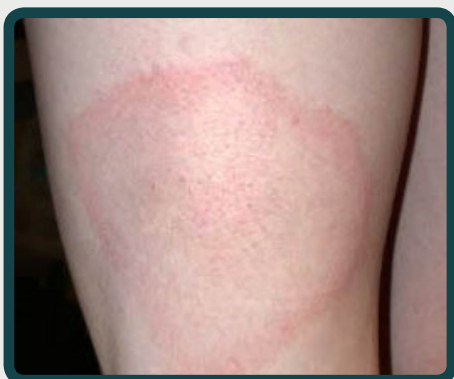

Figure 3. Large erythema migrans lesion on leg with faint 'bull's eye' (© LDA)



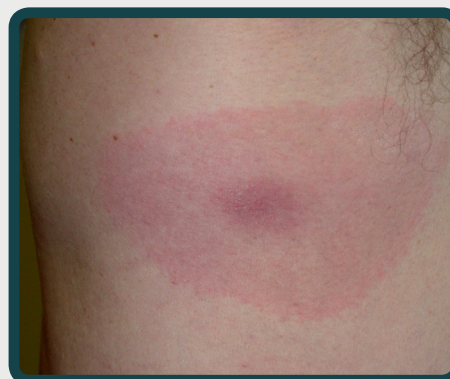

Figure 4. Large erythema migrans lesion under the arm without a central clearing (© LDA)



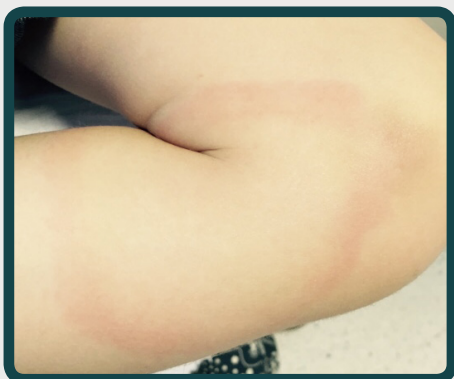

Figure 5. Large erythema migrans lesion on child's leg without a 'bull's eye' (© LDA)



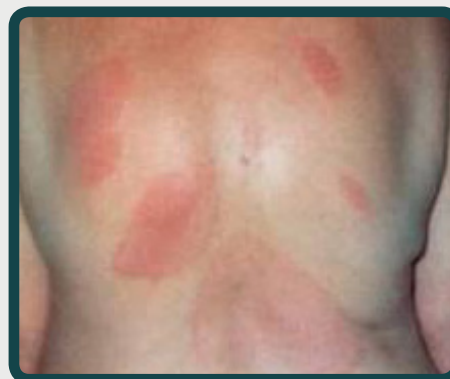

Figure 6. Multiple erythema migrans lesions on back (© PCDS)



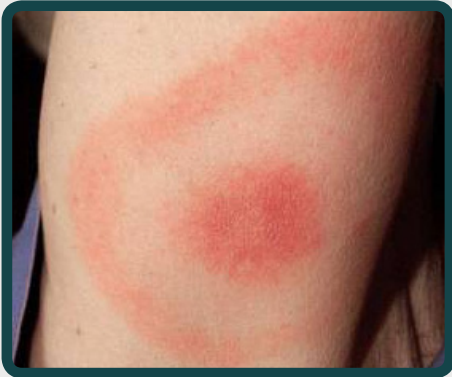

Figure 7. Small erythema migrans lesion with a central clearing and 'bull's eye' (© CDC)



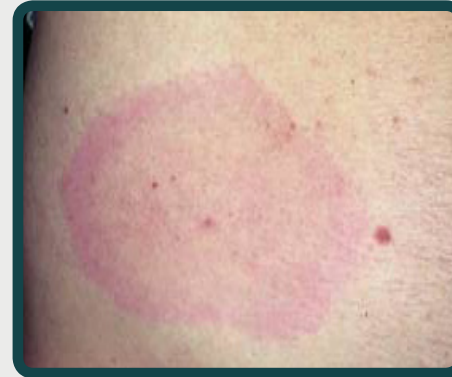

Figure 8. Erythema migrans lesion without a 'bull's eye' (© PCDS)



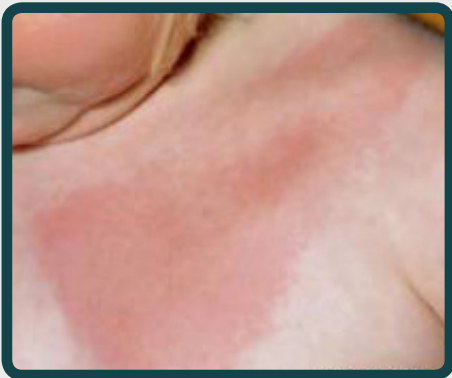

Figure 9. Large erythema migrans lesion on child's shoulder and chest without central clearing or 'bull's eye' (© PCDS)



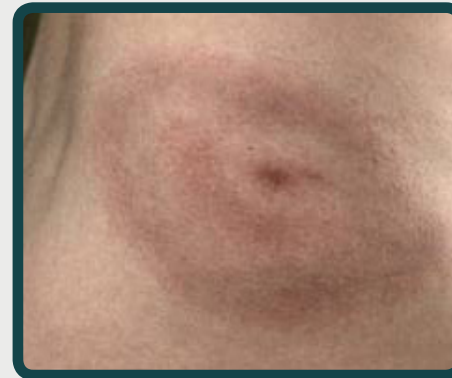

Figure 10. Large erythema migrans lesion on back with central clearing and 'bull's eye' (© PCDS)

All images reproduced with permission from [Lyme Disease Action](#) (LDA), the [Primary Care Dermatology Society](#) (PCDS) and the [Centers for Disease Control and Prevention](#) (CDC), as specified.